

DENTAL READINESS TRAINING

for **MEDICAL PROVIDERS**

- **SPEARR, EMEDS, Flight Surgeons Course,
TAOS, TOPSTAR, IDMT Refresher...**

USAF Dental Evaluation and Consultation Service

DCOM



59th Dental Squadron



Course Date: 1/07
Reviewed/Updated: 11/10
Expiration Date: 11/13

Periodontal conditions

- ◆ Gingivitis
- ◆ Acute Periodontal Conditions
 - Necrotizing Ulcerating Gingivitis (NUG)
 - Periodontal Abscess
 - Herpetic Stomatitis
 - Recurrent Aphthous Ulcers
 - Pericoronitis



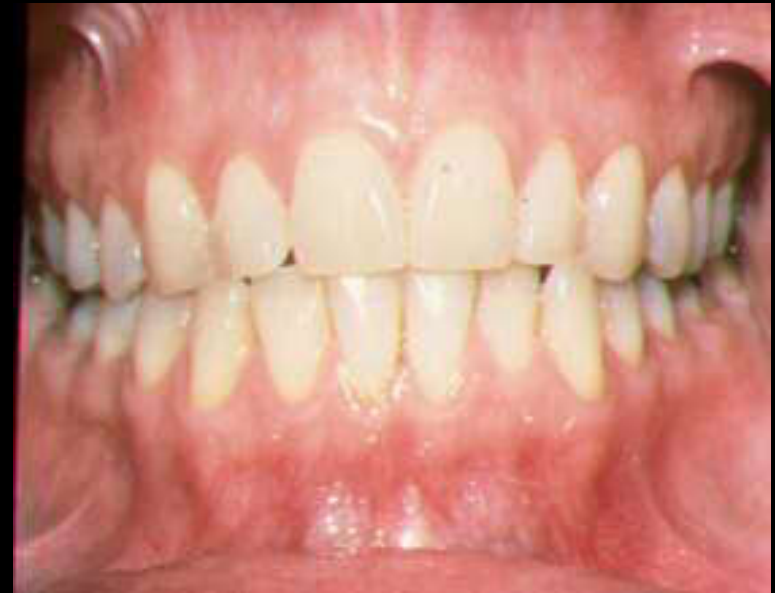

Gingivitis

- ◆ Inflammation of marginal gingiva
 - Swelling and easy bleeding
 - Usually asymptomatic
 - Occurs quickly after interruption of oral hygiene practices
- ◆ Untreated, may progress to NUG in susceptible individuals

Gingivitis



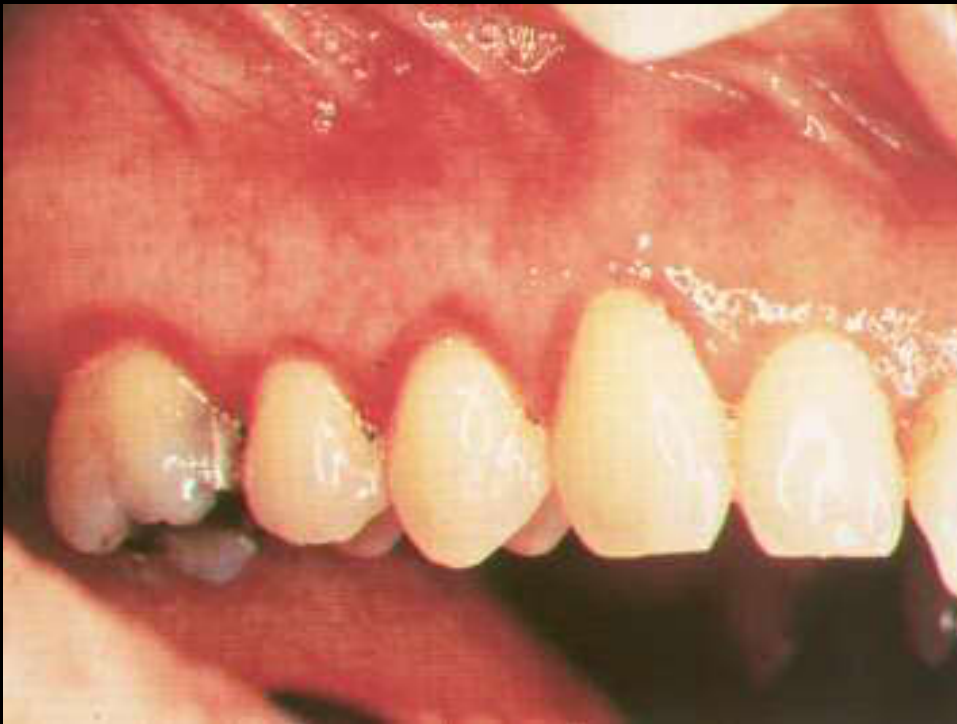

- ◆ Treatment
 - Improvement of oral hygiene
 - Brush
 - Floss
- ◆ Usually resolves in 48–72 hours

N.U.G. Necrotizing Ulcerative Gingivitis



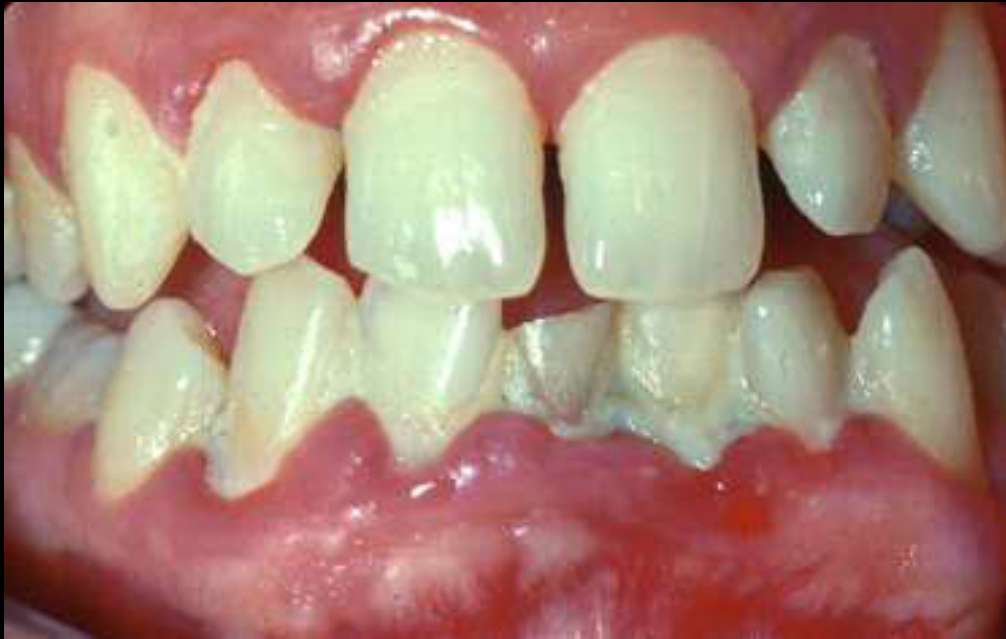

Responsible flora is usually mixed, fuso- spirochetal

- ◆ Previously known as Vincent's Infection or "Trench Mouth"
- ◆ Signs and symptoms include:
 - Acute pain
 - Foul breath
 - Interproximal gingival necrosis ("punched out papillae")

Necrotizing Ulcerative Gingivitis

- ◆ Usually associated with:
 - Poor oral hygiene
 - Situational **STRESS**
 - Smoking
- ◆ NUG is now considered as an oral hallmark of immunosuppression
 - **HIV/AIDS**
 - **Diabetes**
 - **Malnutrition**



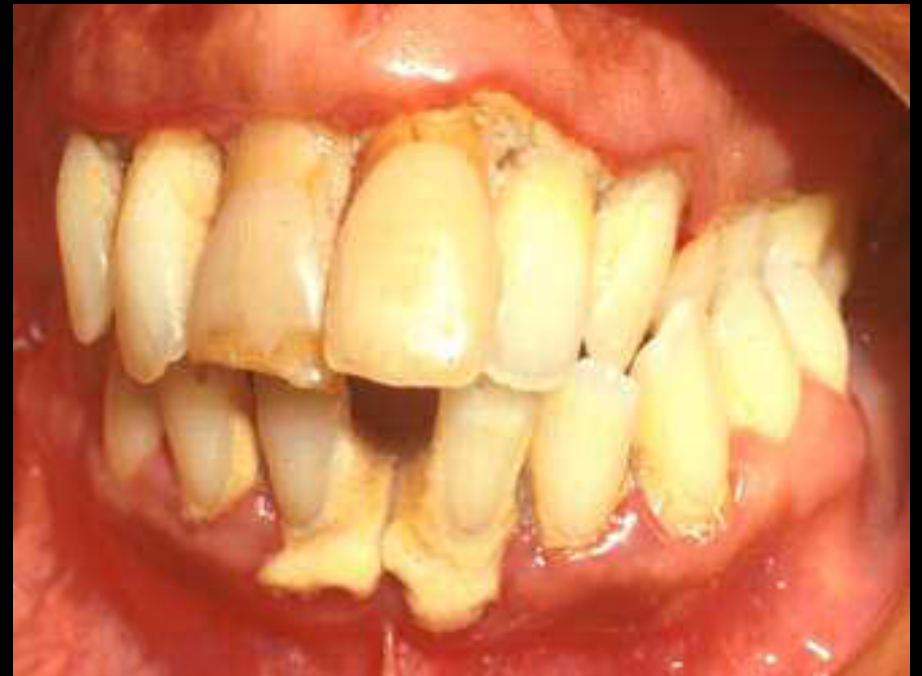

Necrotizing Ulcerative Gingivitis

◆ Treatment

- Debridement (at least aggressive toothbrush use)
- 50/50 mix of viscous lidocaine & mouthwash (if available)
- Antibiotics ONLY if clinical signs of systemic involvement

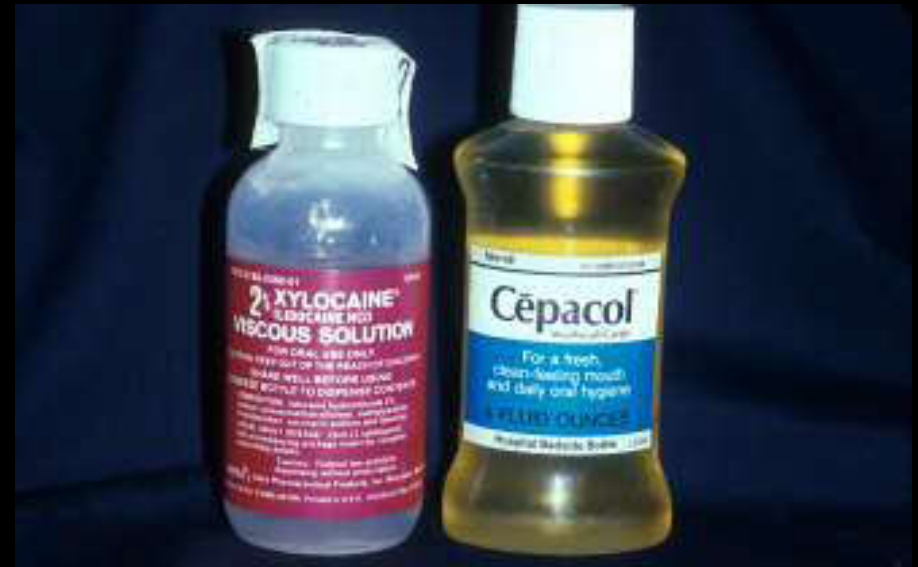

Periodontal abscess

- Usually an acute exacerbation of pre-existing gum and periodontal disease
- Involved tooth most likely mobile to palpation
- Swelling and purulence may or may not be evident
- Diagnose by probing and palpation



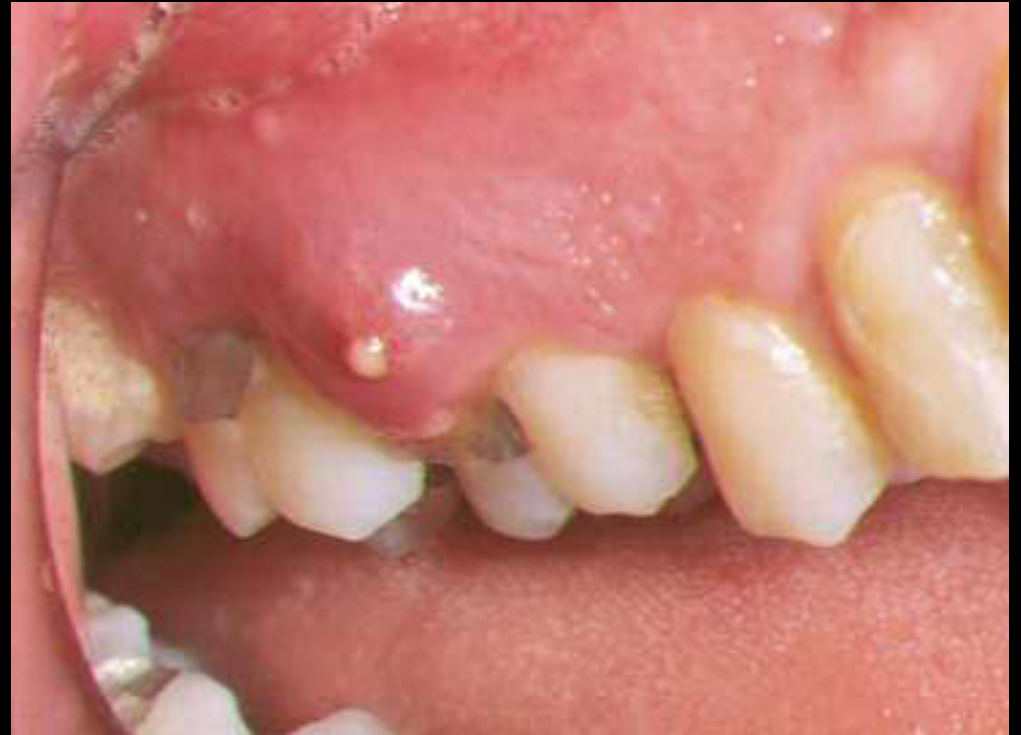

Periodontal Abscess



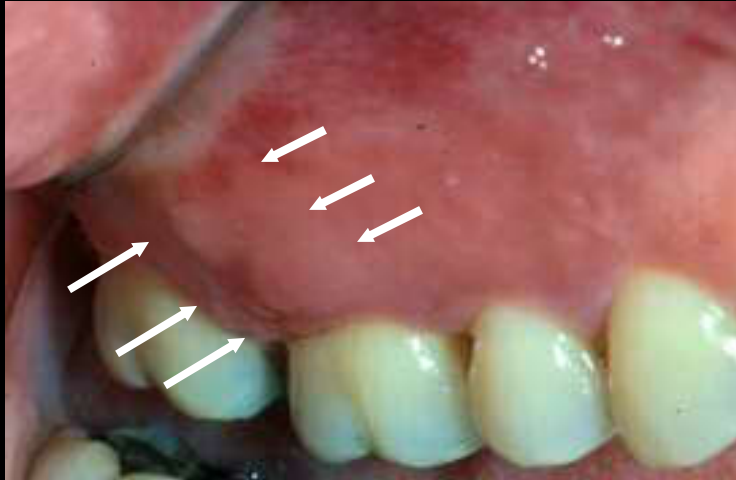

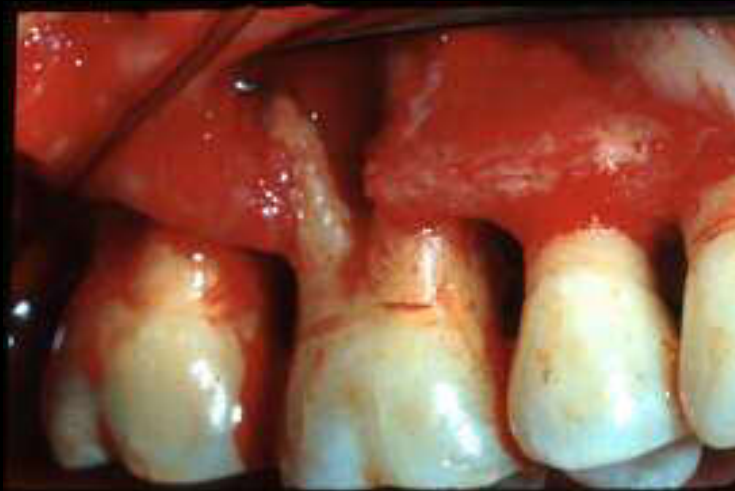

◆ Treatment

- Establish drainage
 - » Incise & drain
 - » Curettage along the tooth root
 - » or Extract
- Irrigation
- Antibiotics if systemic involvement

Pericoronitis

- Frequent emergency among 18-25 year olds
- Inflammation/infection of tissues associated with unerupted or partially erupted teeth (wisdom teeth)
- Multiple etiologic factors
 - » Upper erupted tooth impinging on soft tissue
 - » Foreign body reaction and infection



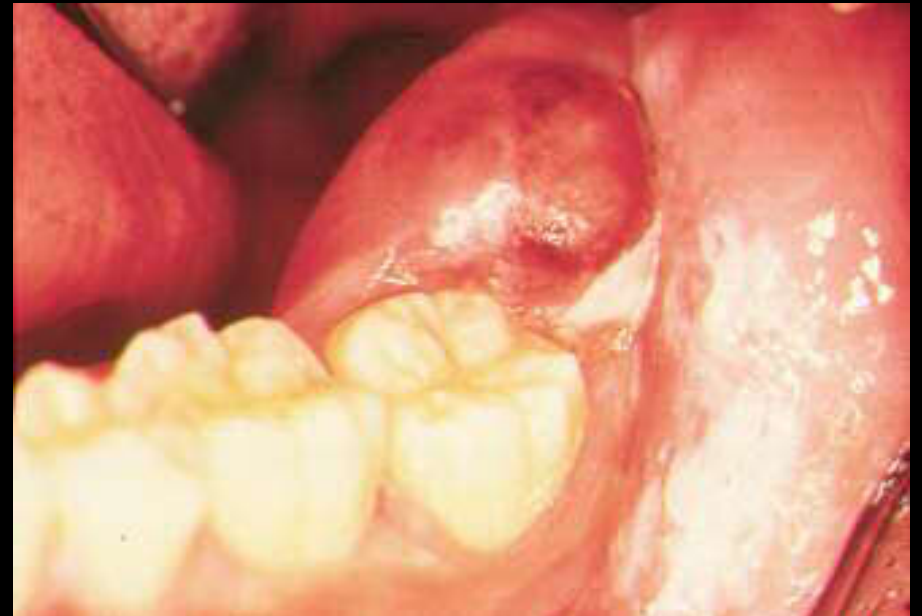

Pericoronitis



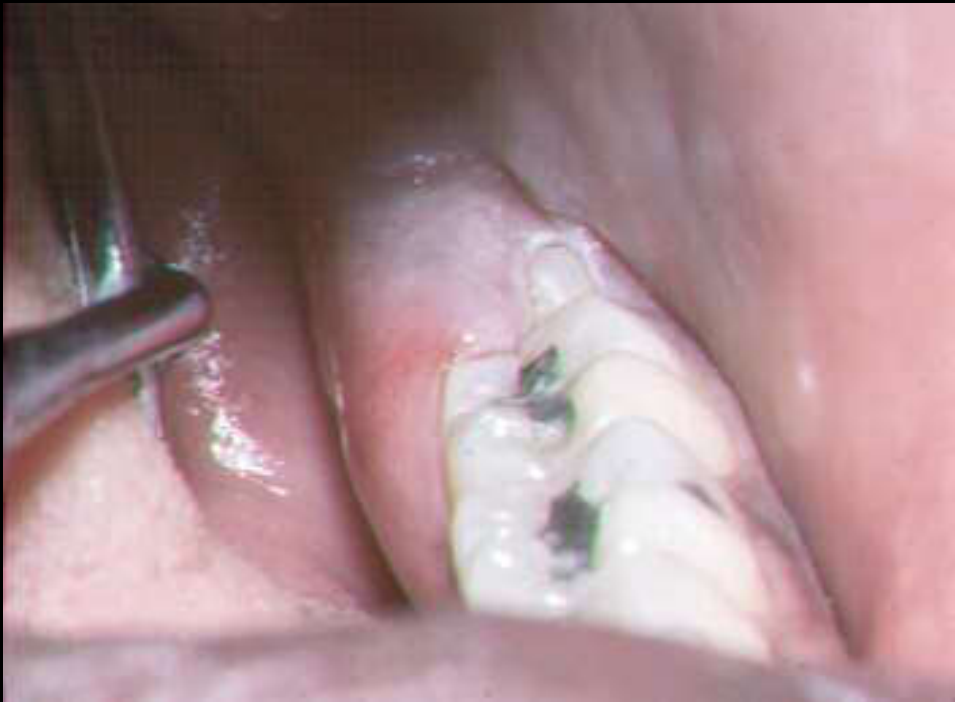

- ◆ May be purely inflammatory, or have varying degrees of frank infection
- ◆ Proximity of parapharyngeal spaces is cause for concern
- ◆ Trismus of muscles of mastication may limit opening
- ◆ Evaluate for systemic involvement (fever, lymphadenitis)

Pericoronitis

- ◆ Aggressive management is indicated
 - Irrigate infected area with saline or Peridex
 - Initiate antibiotic therapy if systemic involvement or space infection is evident
 - Extract opposing tooth that is occluding on inflamed tissue
 - If symptoms are not resolved by conservative treatment, med-evac for removal of affected teeth

Other causes of oral-facial pain:

other things to keep in mind . . .

- ◆ Non-odontogenic causes of orofacial pain which may mimic dental conditions
 - Maxillary sinusitis
 - Sialadenitis
 - Temporomandibular joint pain
 - Angina pectoris (radiating to left posterior mandible)
 - Neuralgia and cluster headaches

Emergent oral pathology

◆ Aphthous ulcers

- Discrete, shallow ulceration
- moveable, unattached intra-oral mucosa
- erythematous halo
- self-limiting,
- 7-10 day duration



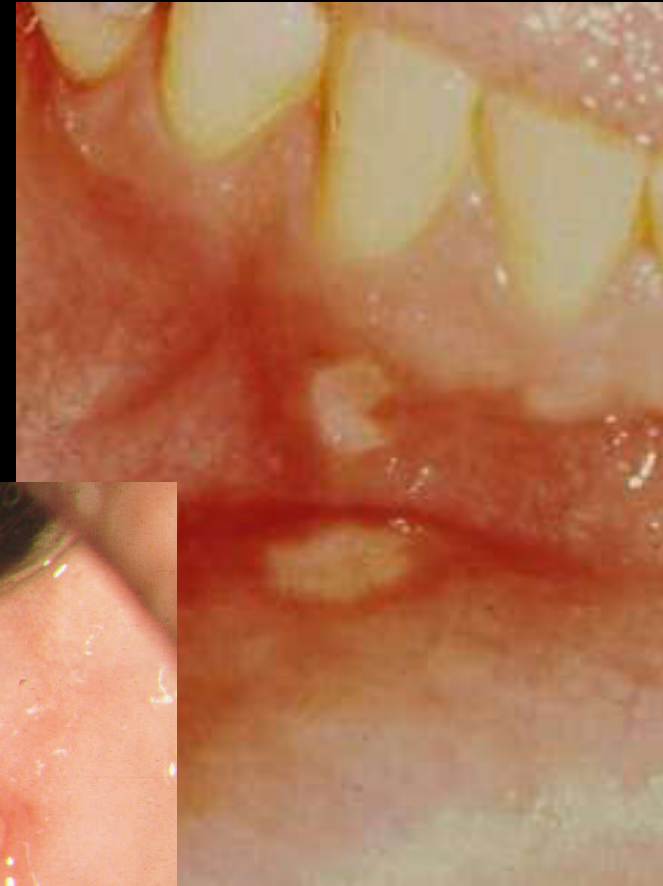

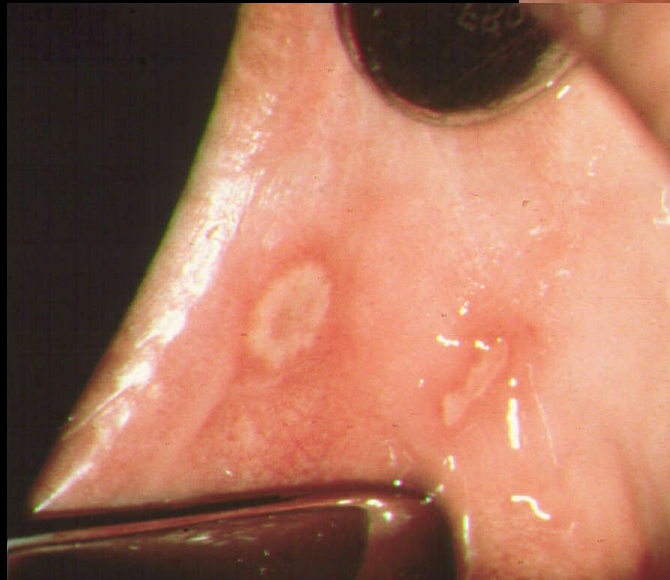

Aphthous ulcers



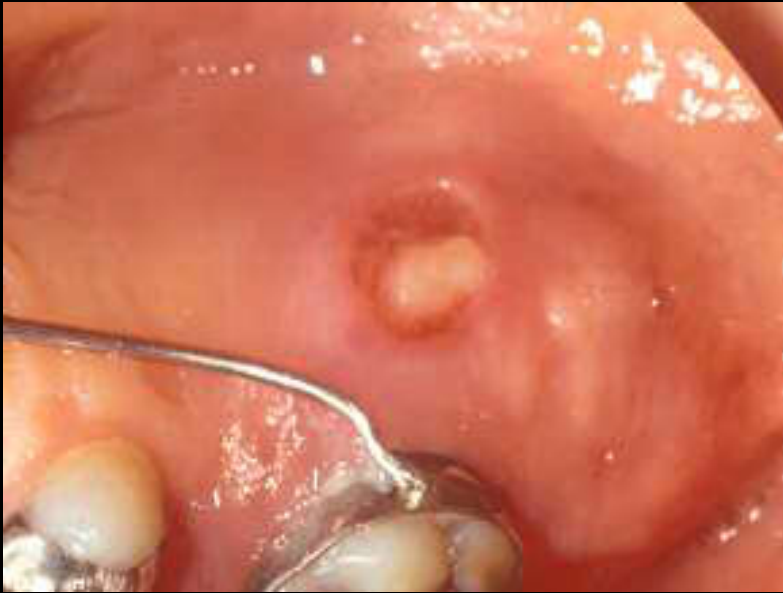

- ◆ Treatment
 - palliative
 - topical meds



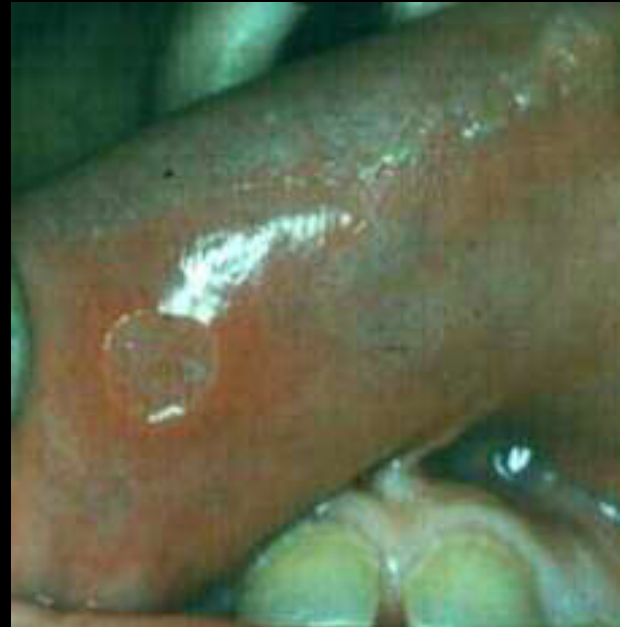

Herpetic gingivostomatitis



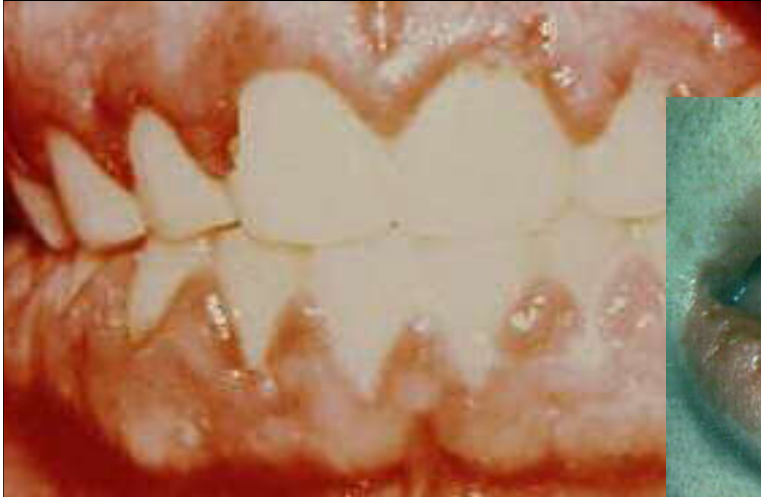

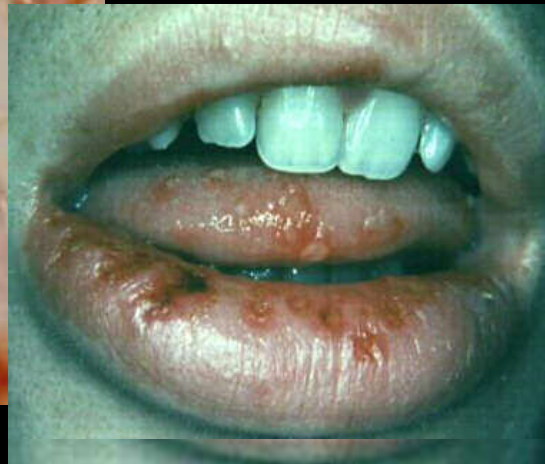

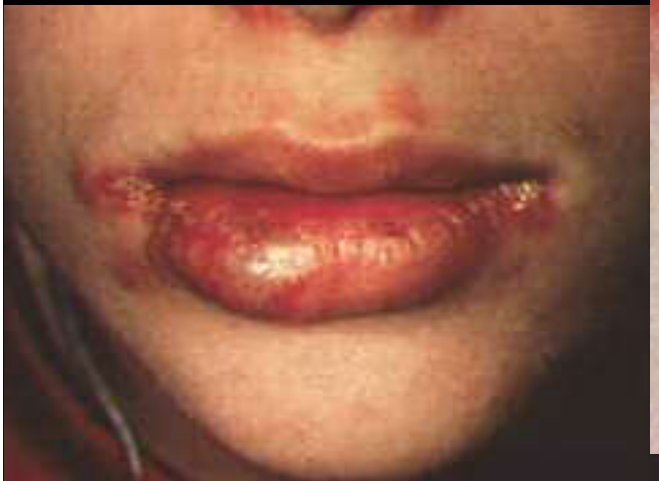

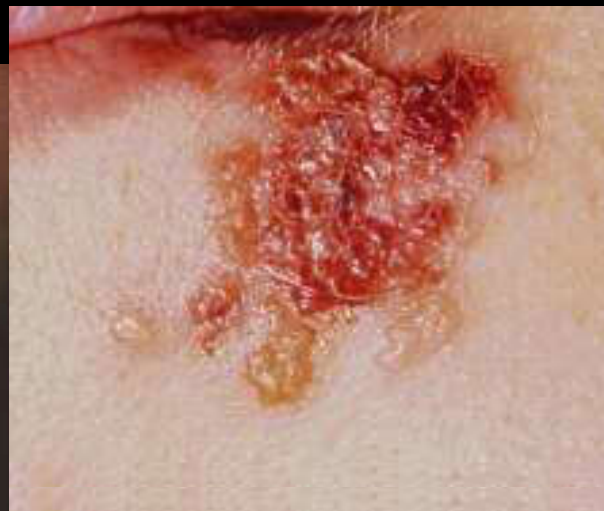

- Contiguous vesicles & ulcers
- Herpes labialis
- Diffuse vesicular eruptions on attached (bound down) intra-oral mucosa
- Herpes simplex 1 & 2
- Primary form may have lymphadenopathy, fever, malaise
- Secondary form will usually just manifest as pain & vesicles

Herpetic gingivostomatitis



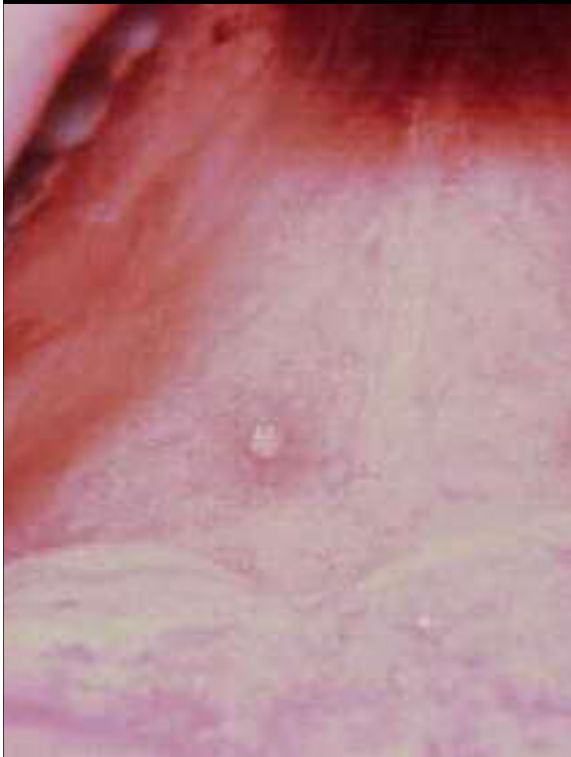

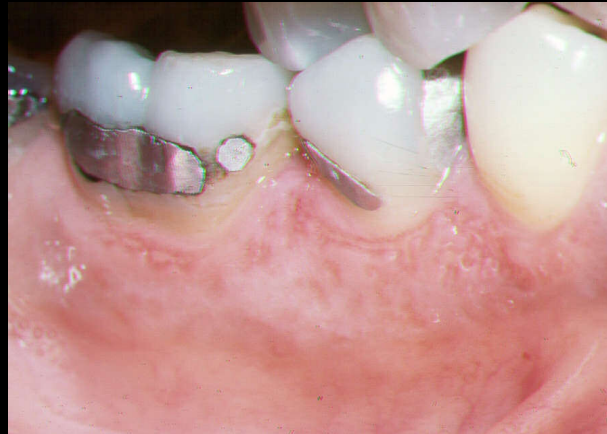

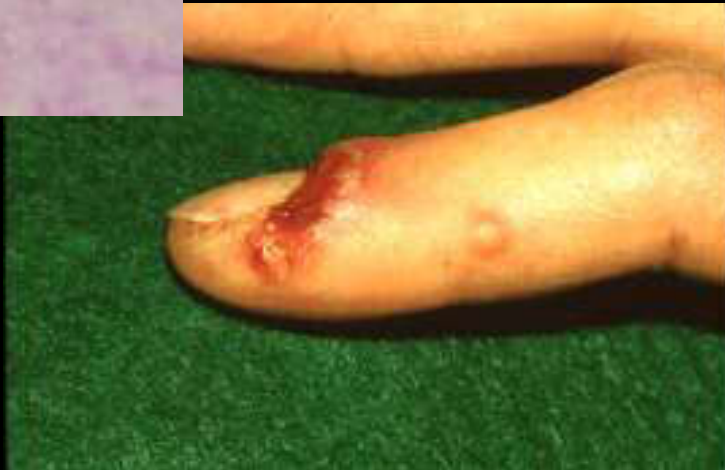

◆ Treatment

- Palliative
- Pain control
 - » topical anesthetics
 - » NO STEROIDS
- Maintain hydration & nutrition

◆ Universal precautions

- Very contagious
- Herpetic whitlow

Temporomandibular disorders

- ◆ Myofascial pain dysfunction syndrome (MPD)
 - Involves muscles of mastication
 - Situational stress is a contributing factor
 - Clenching and bruxism are associated with MPD
- ◆ Temporomandibular joint (TMJ) disorder
 - May involve anterior disc displacement or other pathologic changes in the TMJ
 - Asymptomatic joint noises are not a cause for concern in field and are not always predictive of future problems

TMJ disorders

- ◆ Treatment is palliative
 - NSAIDS, muscle relaxants
 - Moist heat to affected muscles
 - Limit opening, un-necessary function
 - Soft diet as much as possible
 - Pain is frequently cyclical and may resolve with or without intervention

Traumatic dental injuries

- ◆ Crown fractures
- ◆ Tooth Avulsion/Luxation
- ◆ Intraoral soft tissue injury

Crown fractures conservative field Tx

- ◆ Exposed dentin of tooth may be sensitive
- ◆ Dry tooth with cotton
- ◆ Observe if tooth is bleeding from the pulp
 - if not bleeding, cover tooth with Fuji IX
 - If bleeding, will need root canal in near future, but restore with Fuji IX for the current time

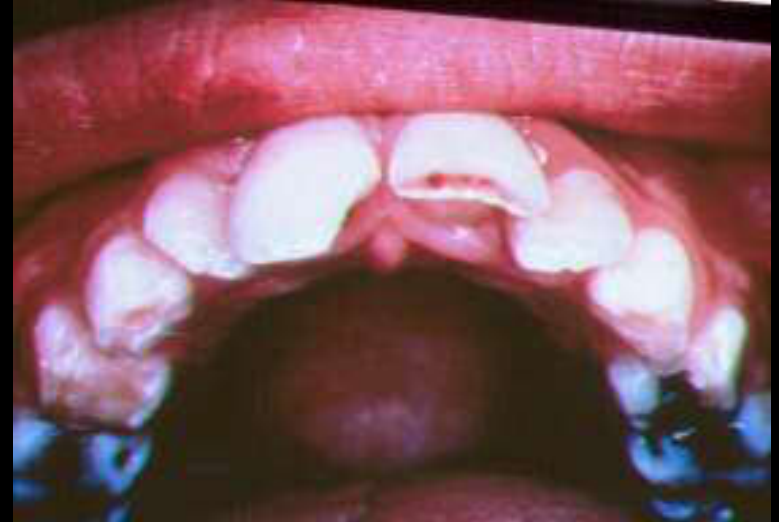

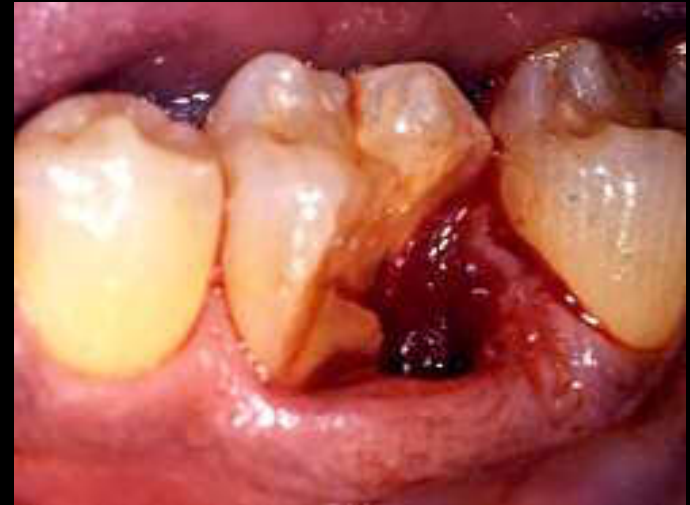

Crown fracture conservative field Tx



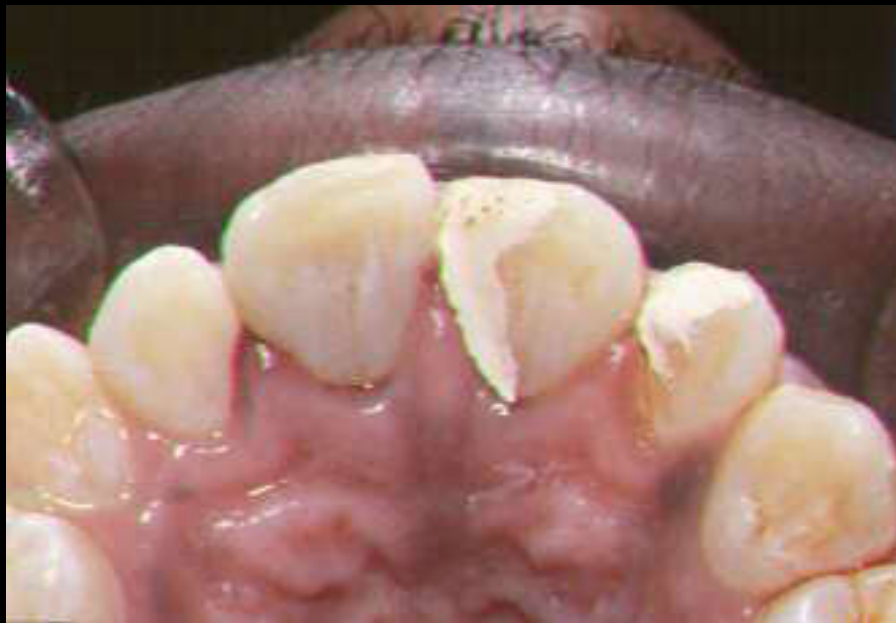

- ◆ Mix Fuji IX material and approximate into fractured areas as well as possible
- ◆ Rx pain meds and evaluate symptoms
- ◆ If signs of irreversible pulpalgia develop, evac for root canal or extraction is indicated

Tooth avulsion



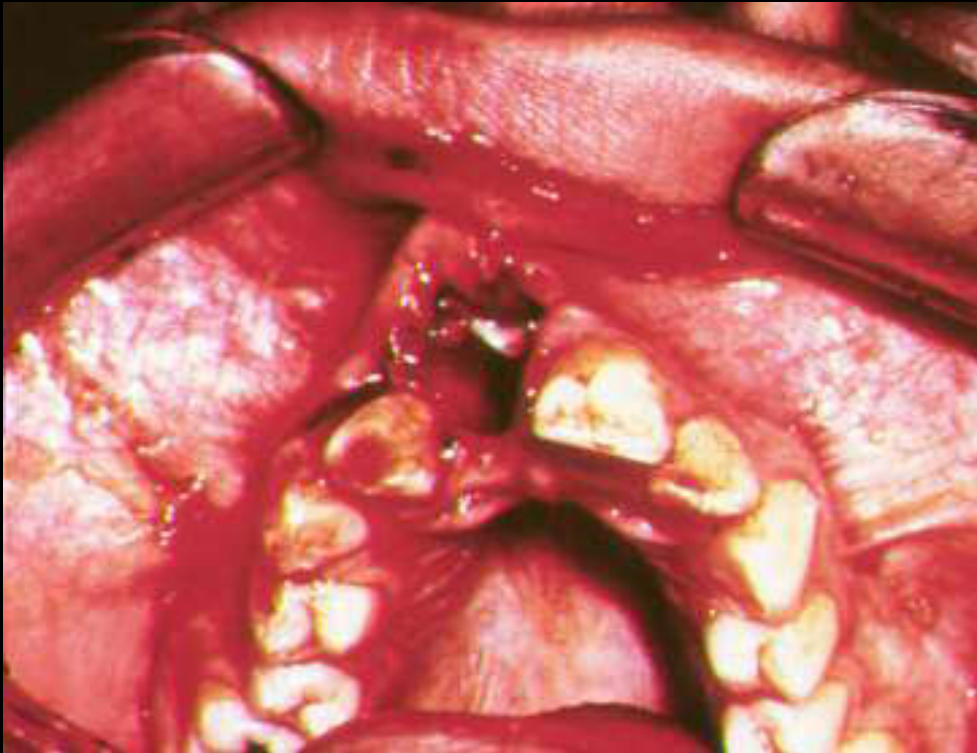

- ◆ Usually anterior teeth
- ◆ If tooth is not recovered assume ingestion or aspiration (check lung sounds--future X-rays may be indicated)
- ◆ Prompt reimplantation critical for good prognosis
 - Rinse with saline or clean water (Do not scrub)
 - Re-implant and stabilize as well as possible
 - Check tetanus immunization

Intraoral soft tissue injuries

- ◆ Isolate source of intraoral hemorrhage
- ◆ Obtain anesthesia by infiltration or block if needed
- ◆ Irrigate and debride, remove foreign debris
- ◆ Close mucosa with 3-0 or 4-0 gut or silk
- ◆ Cover bone--especially over roots
- ◆ For through and through lesions, close intraoral lacerations first



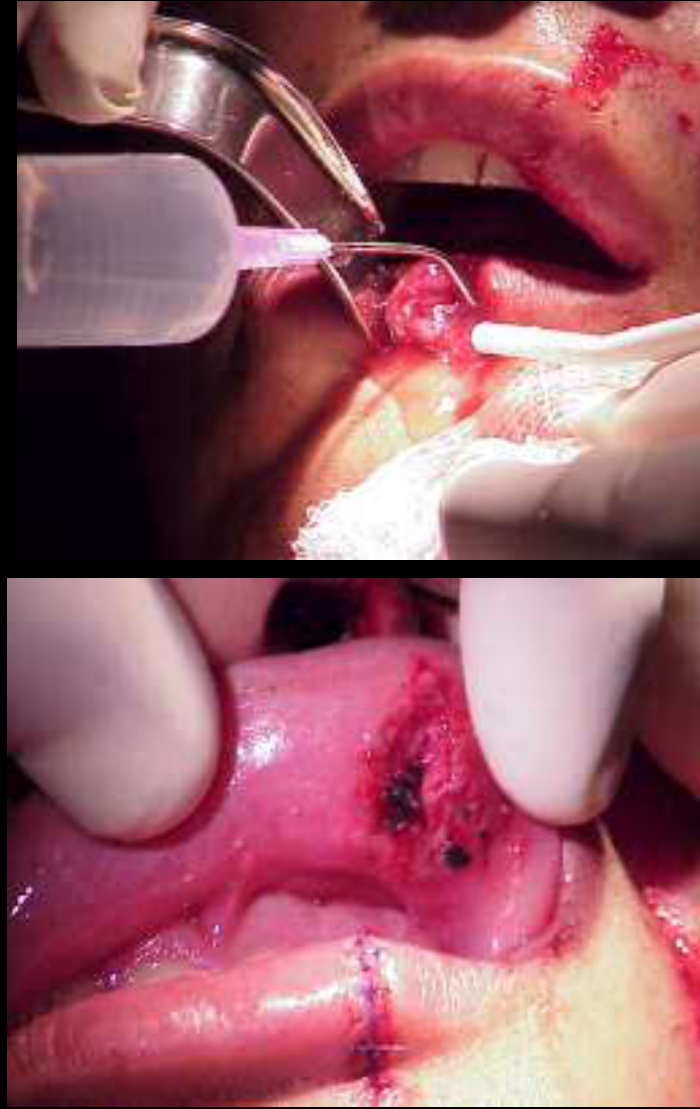

Maxillofacial Trauma

- ◆ Preserve the airway
- ◆ Control of hemorrhage
- ◆ C-Spine stabilization
- ◆ Prevent/control shock
- ◆ Control of life-threatening injuries
 - head injuries, chest injuries, compound limb fractures, intra-abdominal bleeding
- ◆ Extensive vascularity of head & neck can lead to massive blood loss
- ◆ Penetrating injuries need to be explored as can be allowed in field situation



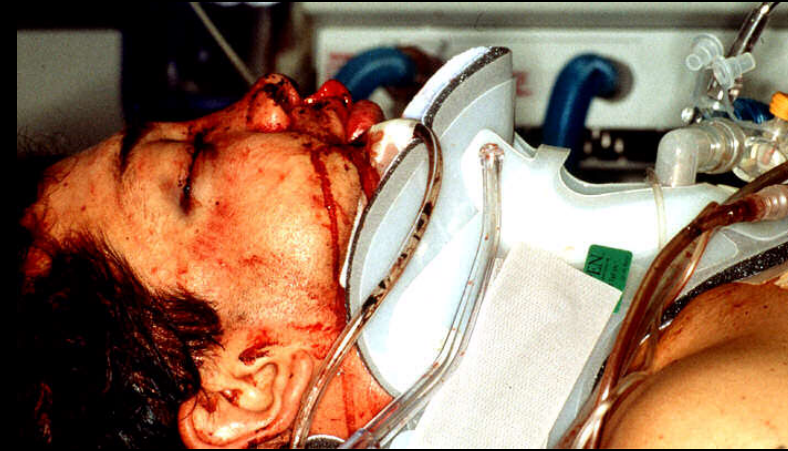

Diagnosis of Maxillofacial Injuries

◆ PALPATION

- Pain
- “Step” Defect
- Crepitus
 - » Bony segments
 - » Subcutaneous emphysema
 - » Mobility



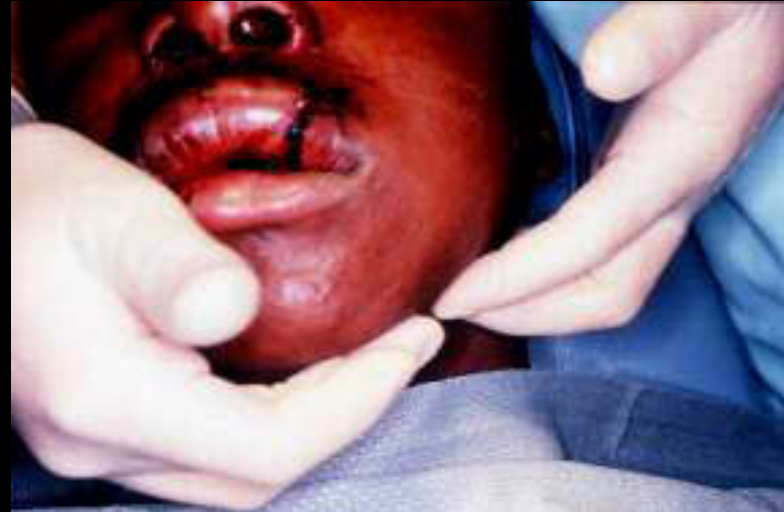

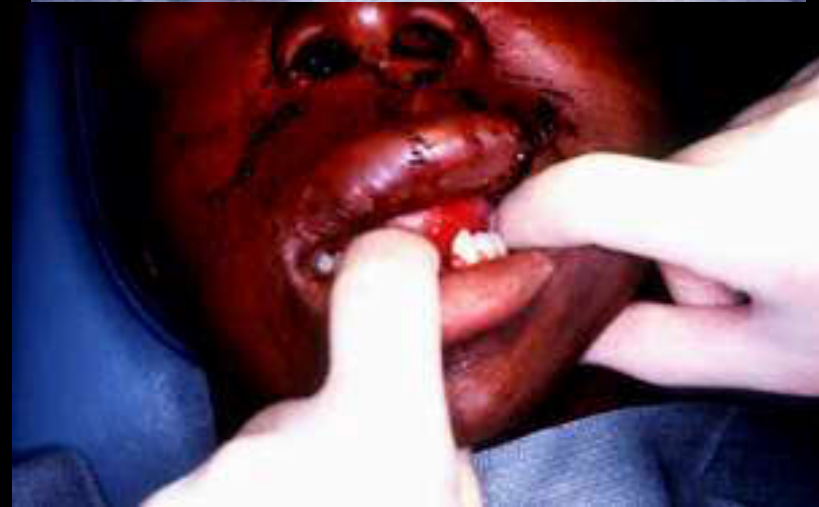

Facial Examination

- ◆ Evaluate for laceration
- ◆ Obvious depression in skull
- ◆ Asymmetry
- ◆ Discharge from nose or ear
 - Assume CSF leak
- ◆ Palpation to note bone discontinuity
 - Bimanually in systematic manner



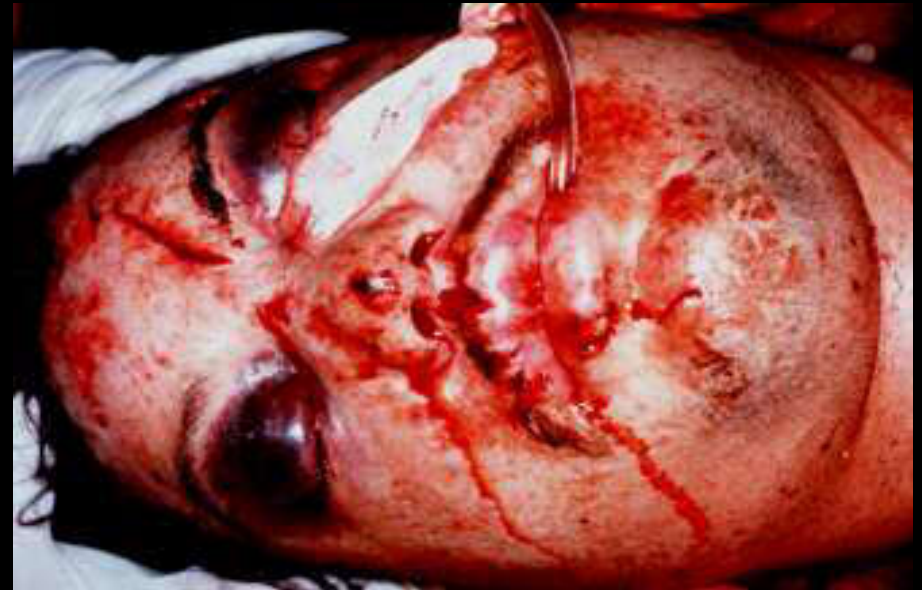

Intraoral Inspection



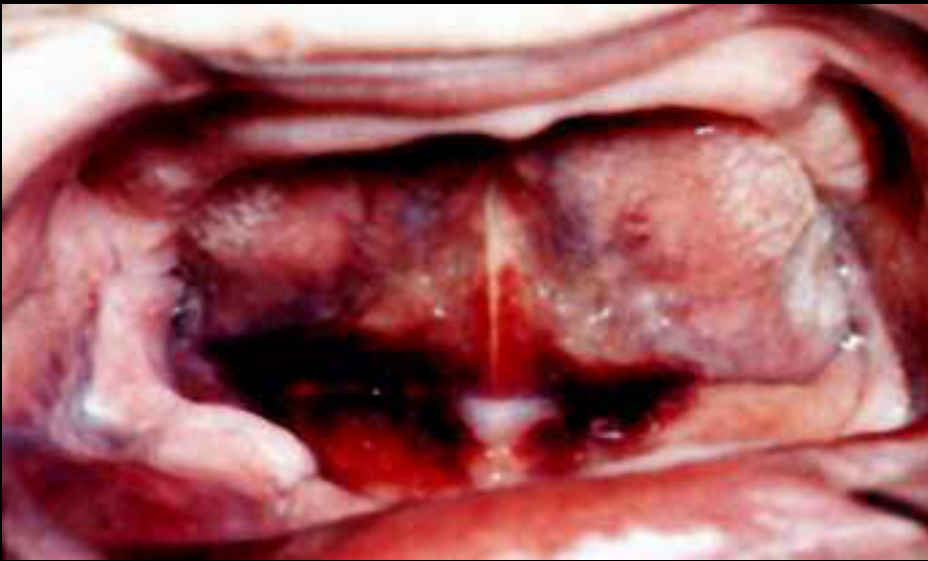

Sublingual ecchymosis
pathognomonic for
mandibular fracture



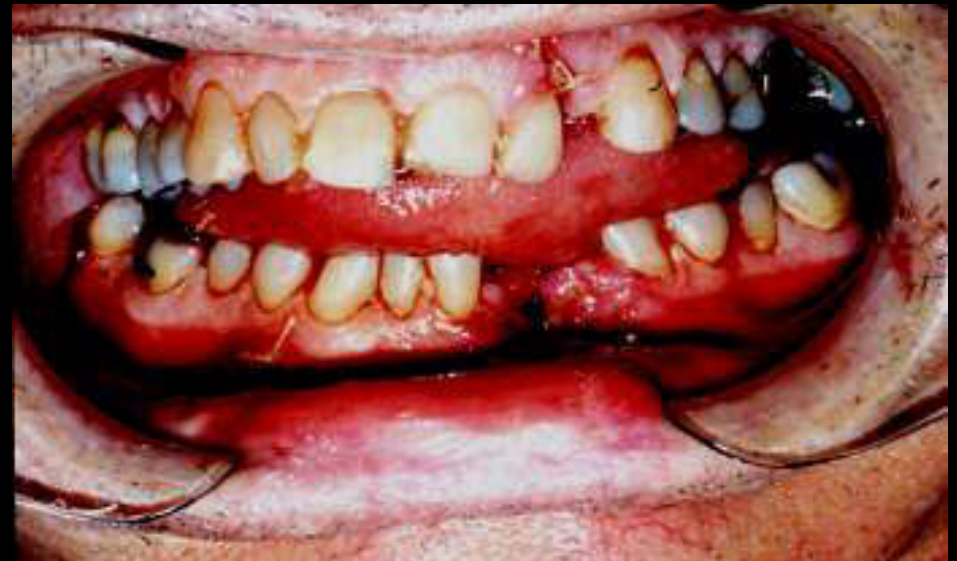

Step defects, ridge
discontinuity,
malocclusion

Mandibular Fractures

- ◆ Mandible is second most common fractured facial bone
- ◆ 50% of mandibular fractures are multiple
 - Examine patient closely and suspect additional fractures



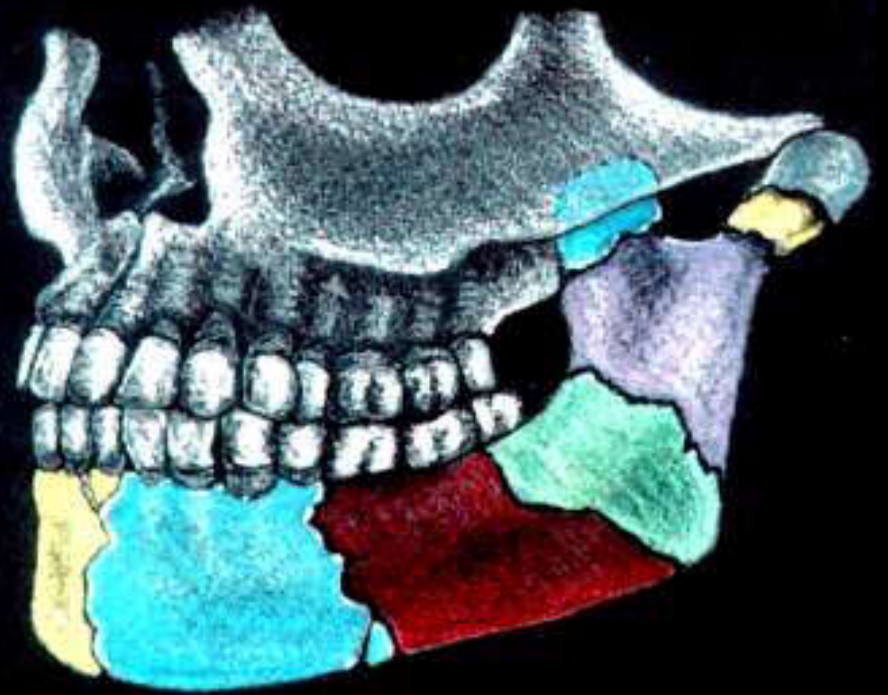

Mandibular Fractures

◆ Clinical Signs and Symptoms

- Tenderness & pain
- Malocclusion
- Ecchymosis in floor of mouth
- Mucosal lacerations
- Step defects inferior border
- Mandibular branch of Trigeminal Nerve Disturbances



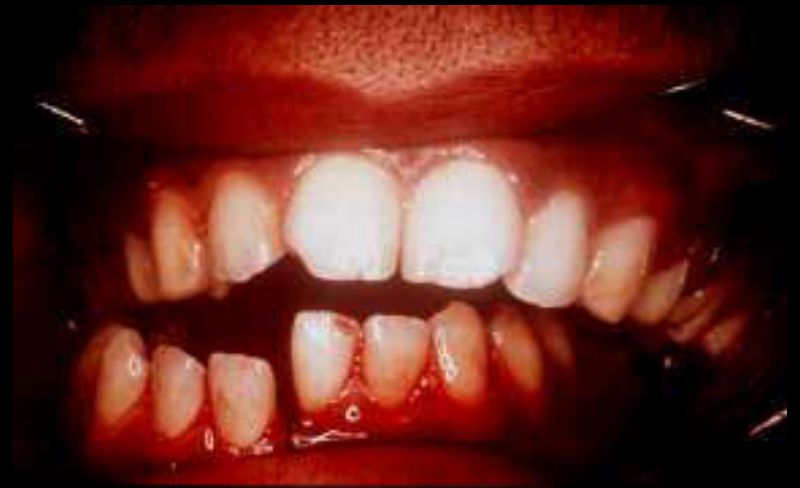

Field Stabilization of Mandibular Fractures

- ◆ Wire fixation to reduce mobility
 - Extraoral fixation
 - Arch bars
 - Ivy loops
- ◆ Antibiotics
- ◆ Fluids and pain management
- ◆ Med Evac for definitive treatment
 - if patient stable, can be delayed
- ◆ Emergency release
 - Motion sickness secondary to AirEvac

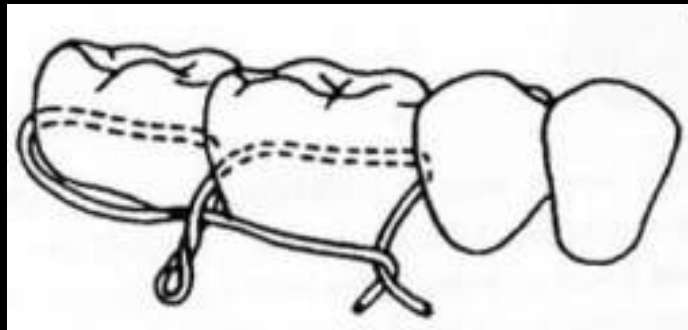

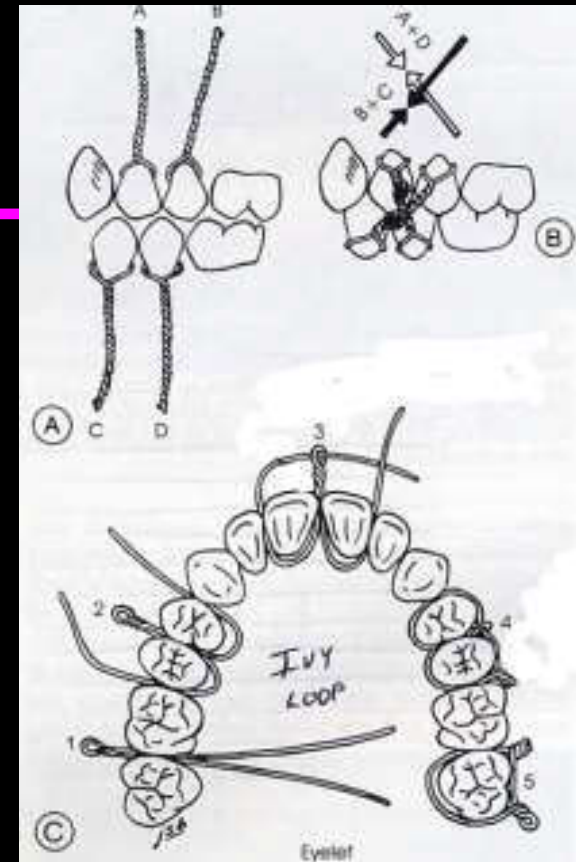

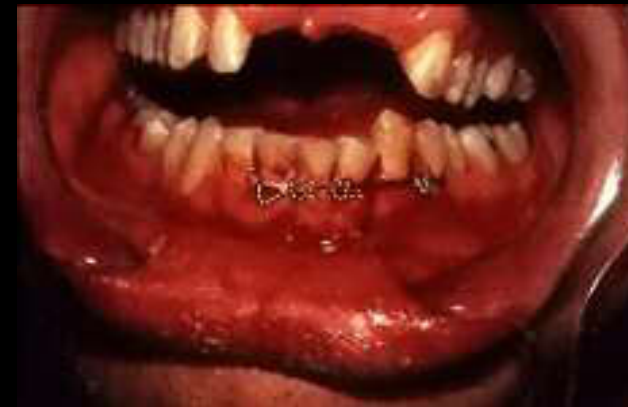

Lefort Classification

- ◆ Weakest areas of midfacial complex when assaulted from a frontal direction at different levels (Rene' Lefort, 1901)
 - Lefort I: above the level of teeth
 - Lefort II: at level of nasal bones
 - Lefort III: at orbital level



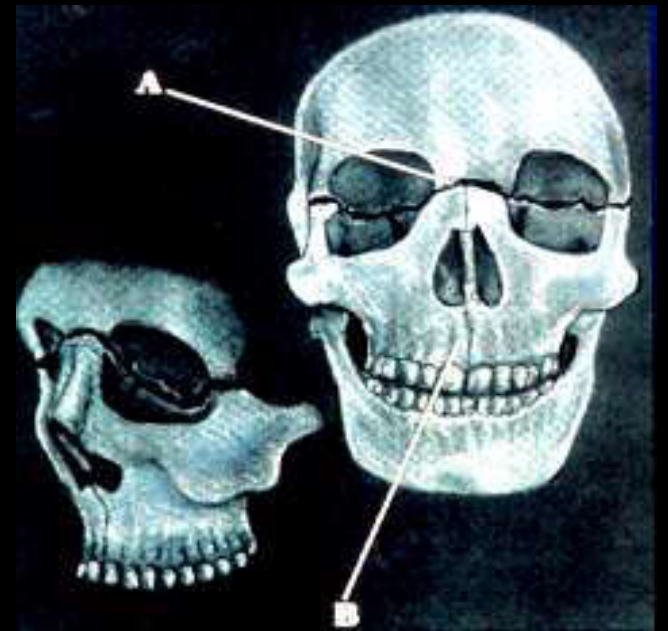

Field stabilization of Lefort I, II & III



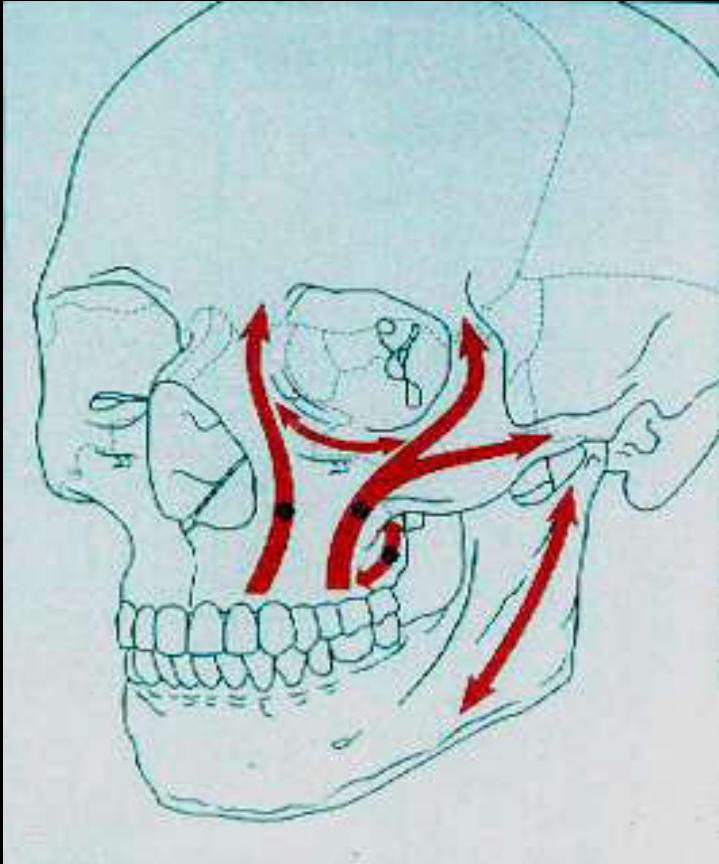

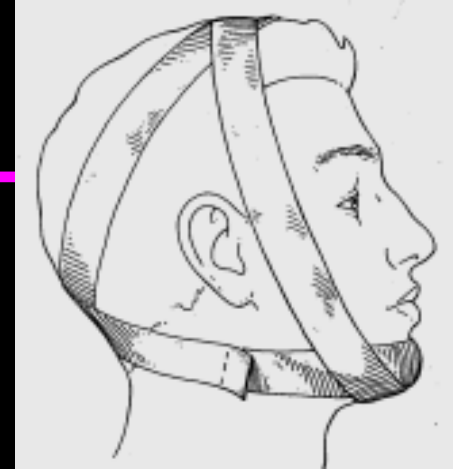

- ◆ ABC's
- ◆ Fluids & pain management
- ◆ Extra-oral stabilization with Barton's bandage if necessary
 - Ensure that airway is not compromised!
- ◆ Med Evac for definitive Tx
 - If patient is stable, can be delayed

Antibiotic considerations

- ◆ Most odontogenic infections still respond to Penicillin (alpha strep-viridans group)
 - Pen VK 500mg, p.o. q.i.d for 10 days
- ◆ If allergic to penicillin:
 - Clindamycin 300mg, p.o. q.i.d. for 10 days
- ◆ If unresponsive to penicillin, empirically assume mixed infection:
 - Clindamycin 300mg, p.o. q.i.d. for 10 days

Local anesthesia for dentistry

- ◆ Infiltration along 2nd division trigeminal (maxilla)
- ◆ Nerve block 3rd division trigeminal (mandible)

Local Anesthesia - armamentarium

- Aspirating Syringe
- 1.8 ml cartridge
- Sterile Disposable Needle
 - » Long: 1 5/8 inches
 - » Short: 1 inch



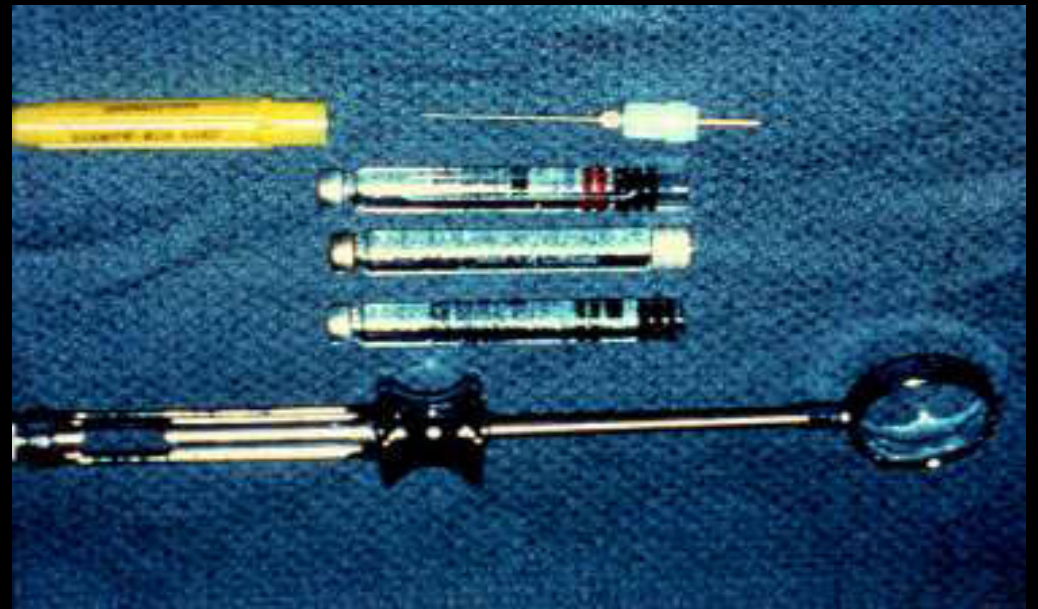

Common dental needles

Maxillary
infiltration &
soft tissue

30 gauge, short

27 gauge, short

Mand
block

27 gauge, long



Dental Anesthetic Solutions

Lidocaine

- 1.8ml carpule of 2% Lidocaine
 - » 36 mg lidocaine
 - » .018 mg epinephrine
- 60-90 minutes pulpal anesthesia
- 3-4 hours mucosal anesthesia



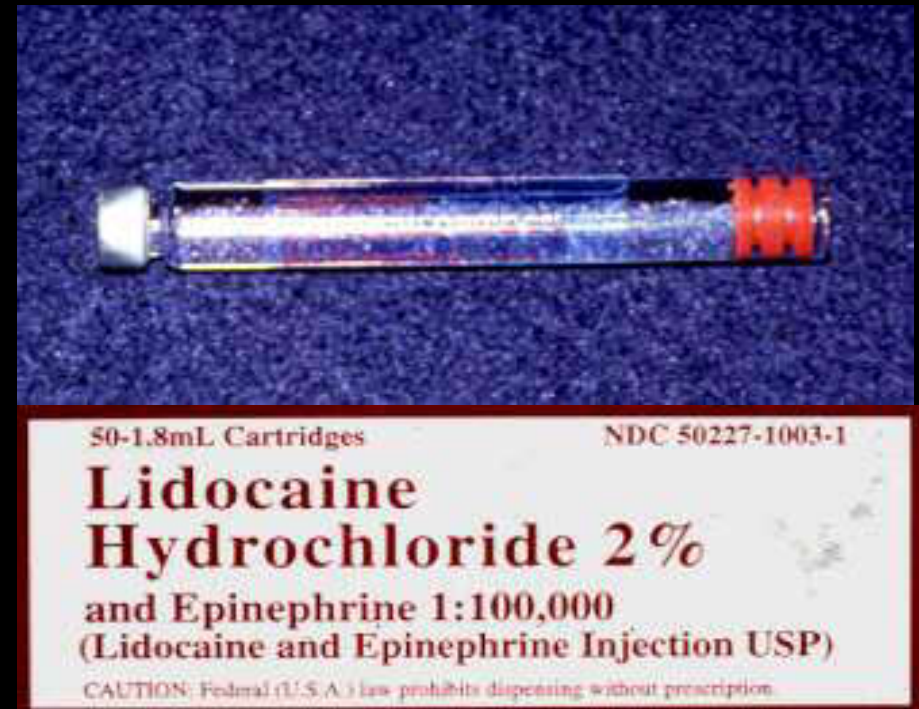

Dental Anesthetic Solutions

Marcaine

- 1.8ml 0.5% bupivacaine
- 1:200,000 Epinephrine
- Extended pulpal & mucosal anesthesia
 - » 90-180 min pulpal
 - » 4-9 hours soft tissue



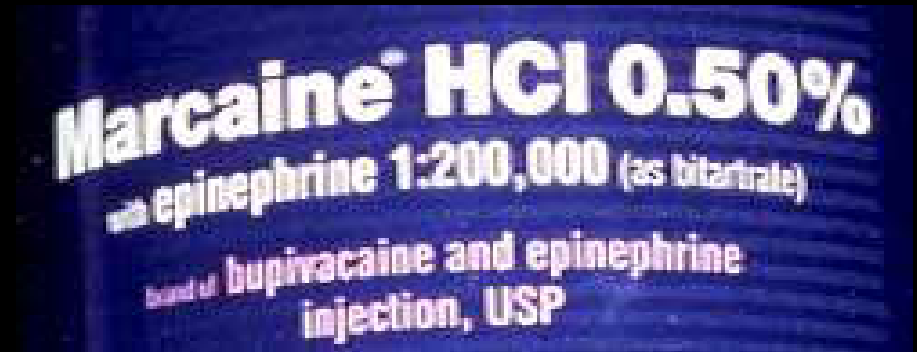

Dental Anesthetic Injections

Infiltration

- Injected directly in the area to be anesthetized
- Mechanism is diffusion
- Indicated in porous bone (Maxilla)
- Short 27 or 30 gauge needle
- Onset: 2-3 minutes

Dental Anesthetic Technique

Maxillary Infiltration Injection

- Short needle, 27 or 30 gauge
- Penetrate soft tissue over root apex
- Direct the needle toward bone (45 degrees)
- Contact bone and aspirate
- Inject one-half to three-quarters carpule
- Repeat for each tooth
- Usually WILL NOT anesthetize palatal tissues



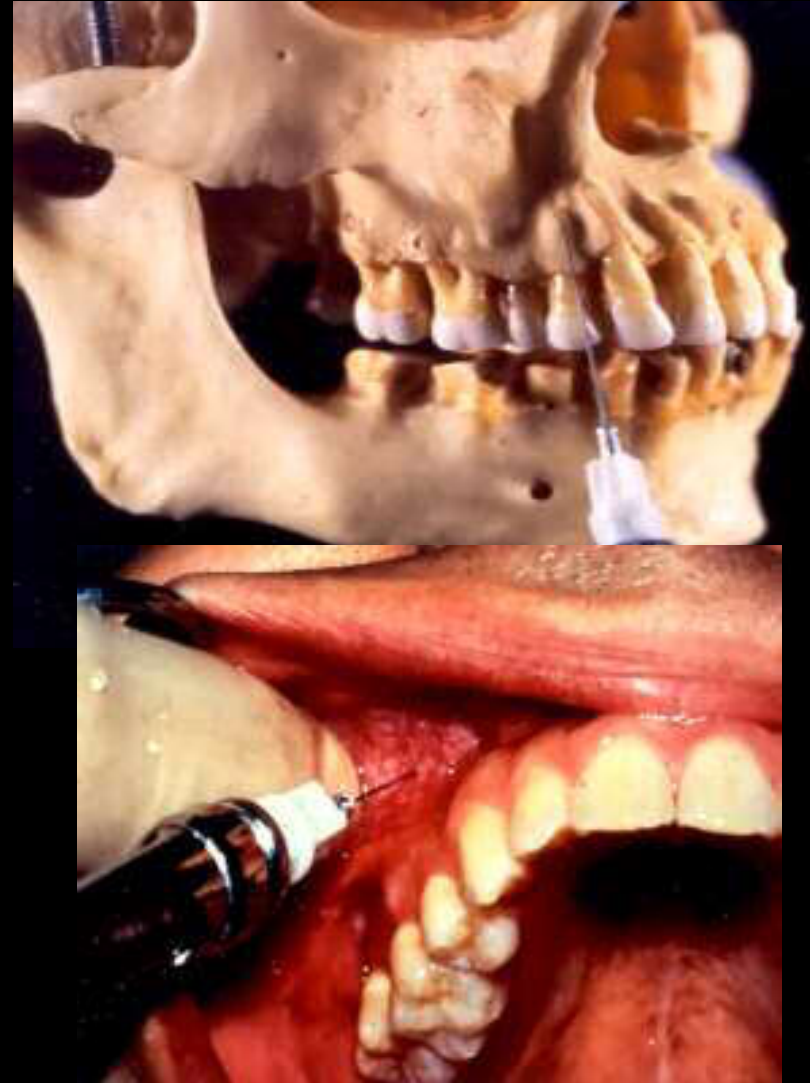

Dental Anesthetic Technique

Maxillary Palatal Tissues

- Locate a point half the distance between the midline and the tooth
- Penetrate to bone
- Aspirate
- Inject no more than one-quarter carpule
- *Be ready,...is a painful injection*



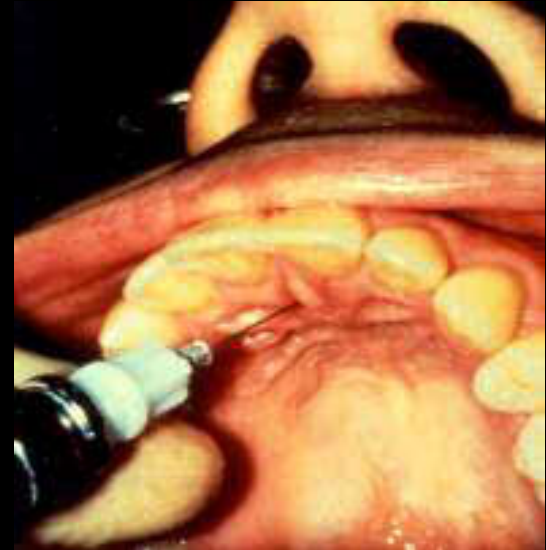

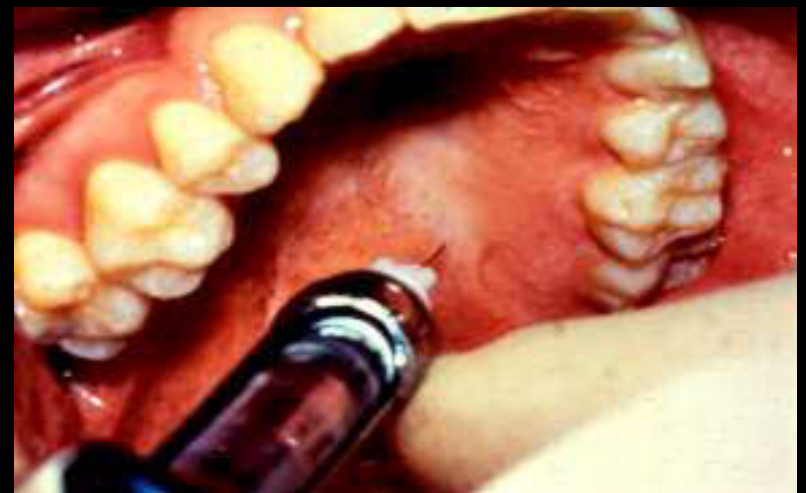

Mandibular Nerve Block

◆ Inferior Alveolar, Lingual Nerve Block

- 27 gauge needle, long
- Parallel to mandibular occlusal plane
- Palpate (thumb) anterior ramus of mandible (intra-orally) at Coronoid Notch
- Grasp posterior border of ramus with index finger (extra-orally)
- Injection approach from contralateral bicuspid



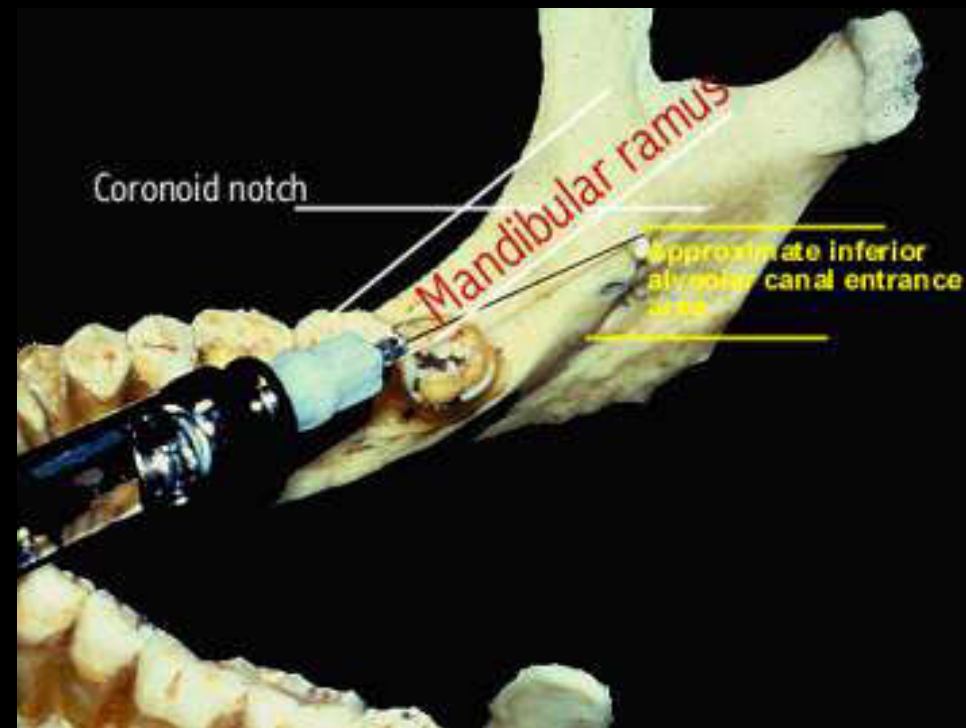

Mandibular Nerve Block

- ◆ Inferior Alveolar, Lingual Nerve Block (con't)
 - Contact bone or go 3/4 length of needle
 - Aspirate
 - Deposit 3/4 carpule SLOWLY
 - Withdraw slightly; aspirate; inject remainder (lingual nerve block)
 - Successful block will provide ipsilateral numb tongue & lip to midline



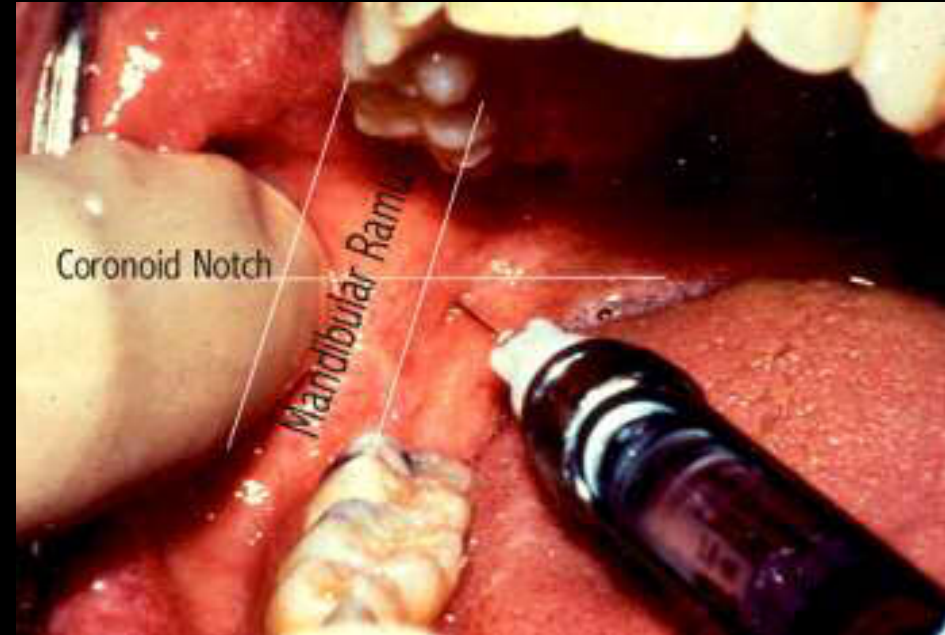

Mandibular Buccal Soft Tissue

Long buccal nerve anesthesia

- Penetrate mucosa posterior and lateral to the tooth to be treated
- Anterior, medial ramus
- Aspirate
- Deposit no more than 1/4 carpule



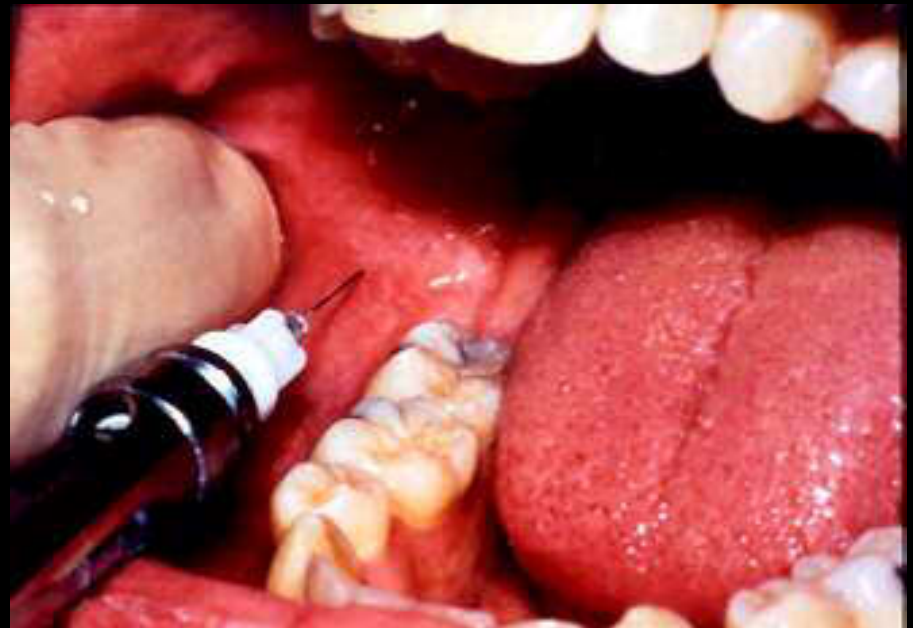

Basic exodontia for the field

- For the resolution of problems that cannot wait or not feasible for evacuation
- Mechanical process in which the bone around the teeth is expanded to the point that tooth can be removed

Basic exodontia instruments



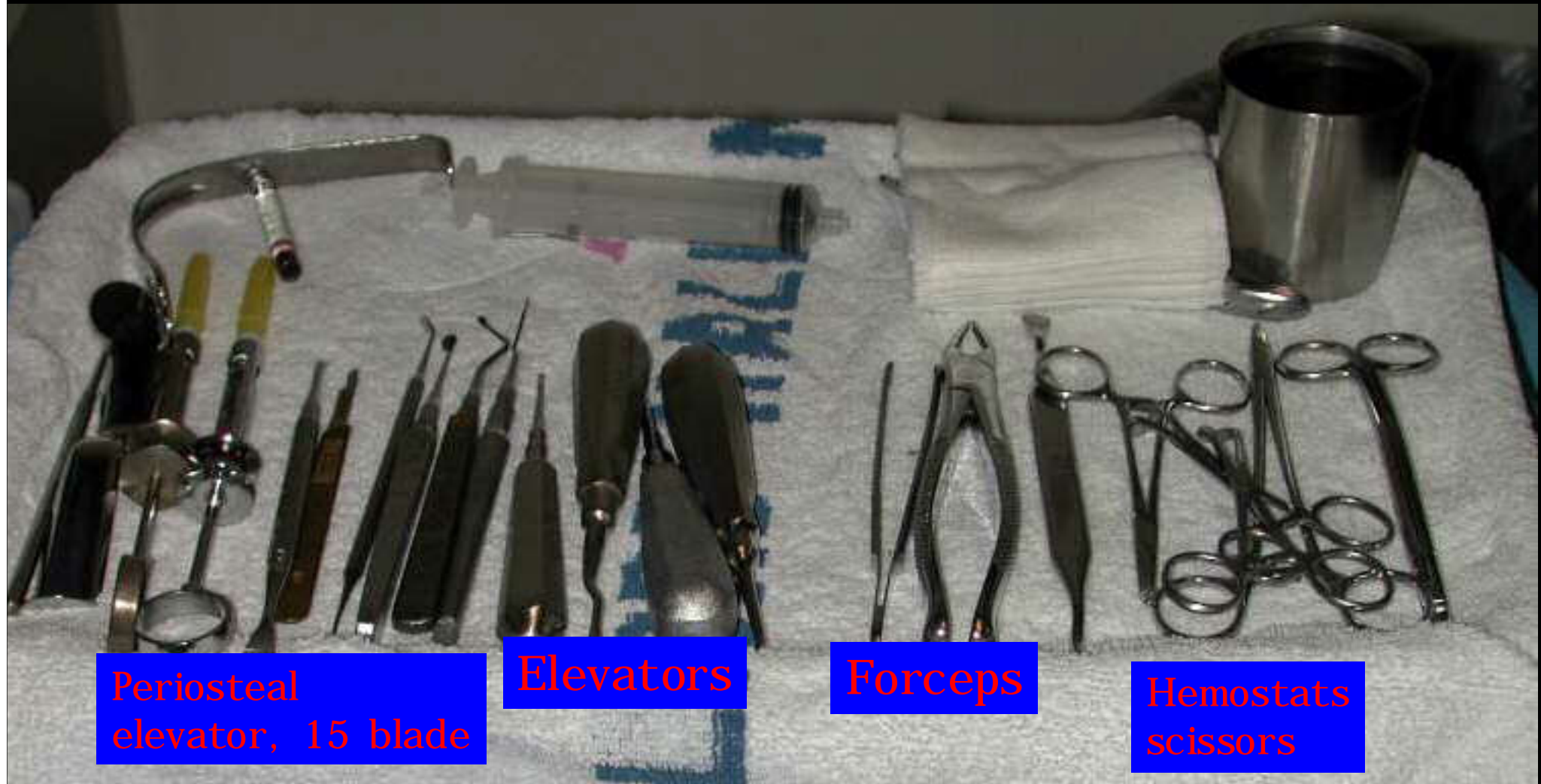

Periosteal
elevator, 15 blade

Elevators

Forceps

Hemostats
scissors

Patient positioning



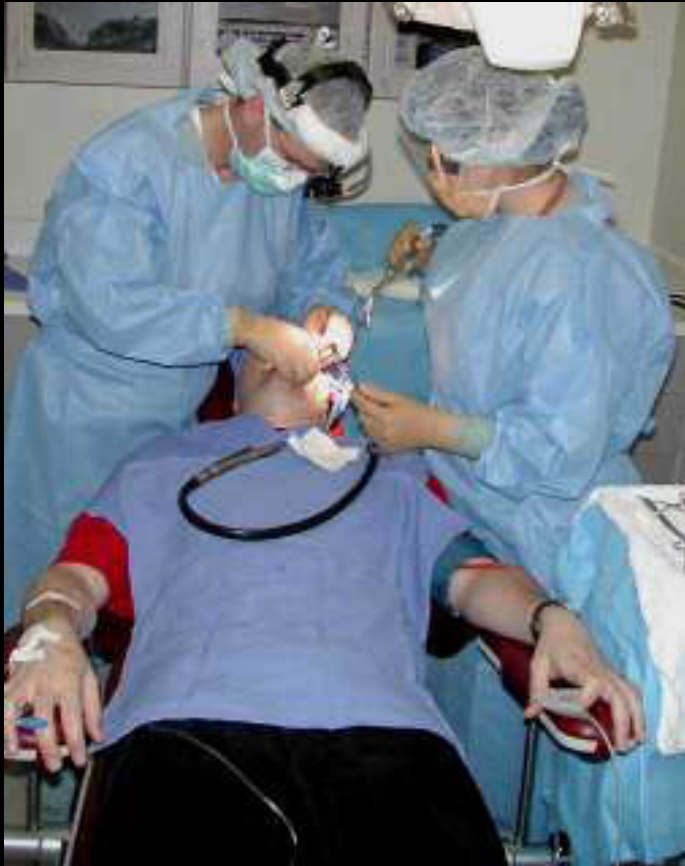

- Head wrapped in sterile towel
- Reclined to supine position
- Position over patients head for direct vision and mechanical advantage to leverage force

Periosteal elevator



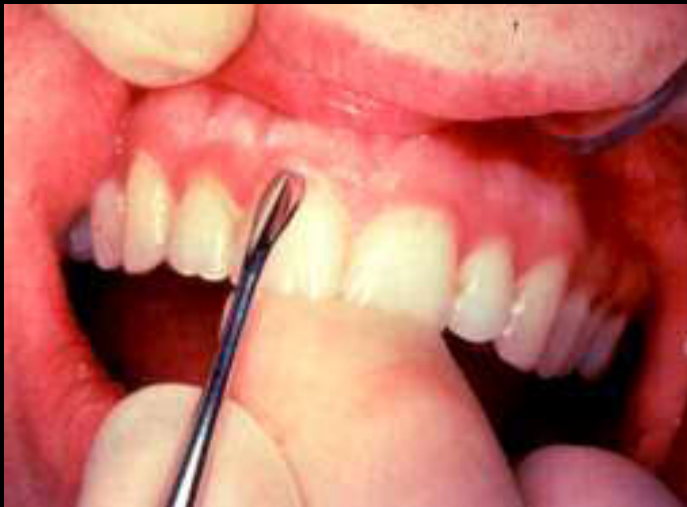

- ◆ Used to sever gingiva connection to teeth
- ◆ Apply force to base of gingival sulcus to crest of bone to sever gingival fibers

Elevation of teeth



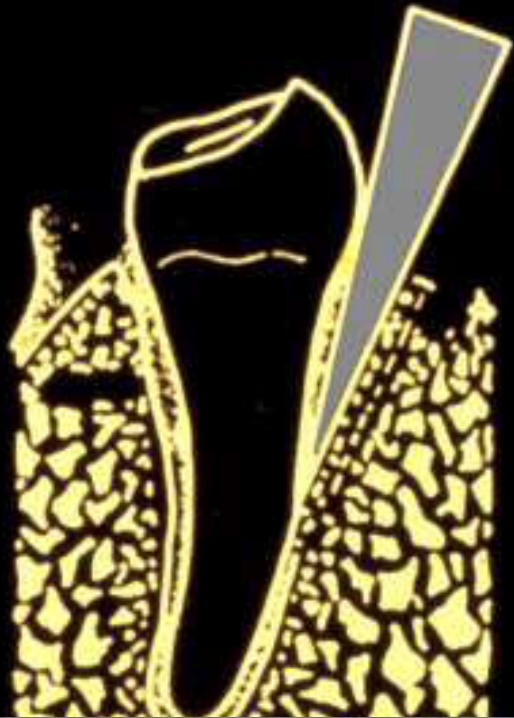

- ◆ Uses leverage at a mechanical advantage point used to luxate tooth in alveolar socket
- ◆ Movement of tooth expands alveolar bone to allow tooth to be removed
- ◆ Start with smaller elevator (301) and move to larger (92) as tooth luxates

Elevation of teeth



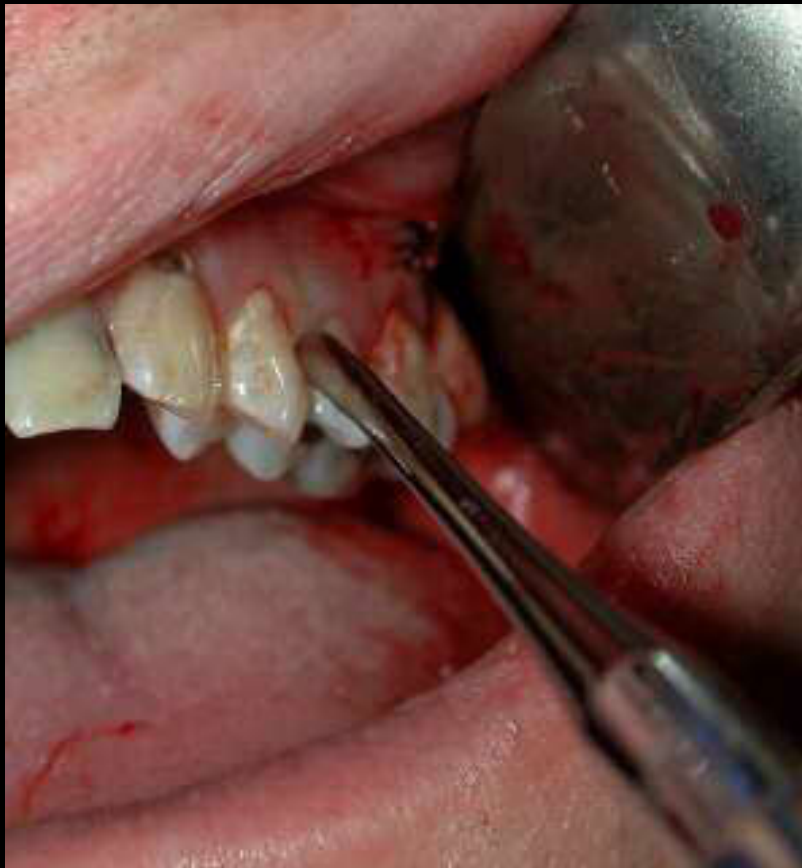

- Wedge elevator between tooth and bone at neck of tooth and rotate handle with slight twisting, quarter-turn movement
- Observe for tooth movement
- Do not use excessive force
 - » Crown fracture
 - » Loosen adjacent teeth
- As tooth loosens, move elevator more into bone towards root end

Forceps delivery of teeth



- After suitable loosening of tooth with elevators
- Accomplished with forceps designed to grasp roots of teeth
- Continues the alveolar expansion started with elevators
- Delivers the tooth from the alveolus

Forceps



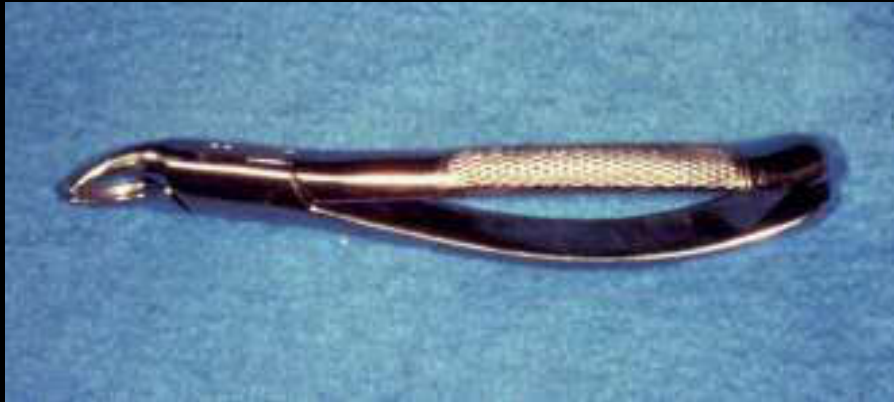

Maxillary (150) Forceps
Handles opposite direction
of forceps beaks



Mandibular (151) Forceps
Handles in same direction
of forceps beaks

Initial forceps placement

- Seat inside beaks first, then outside
- Seat as far down under gums towards bone as possible
- Seat beaks parallel to long axis of tooth
- Close handles and apply pressure to firmly grip tooth
- Support bone around tooth with other hand



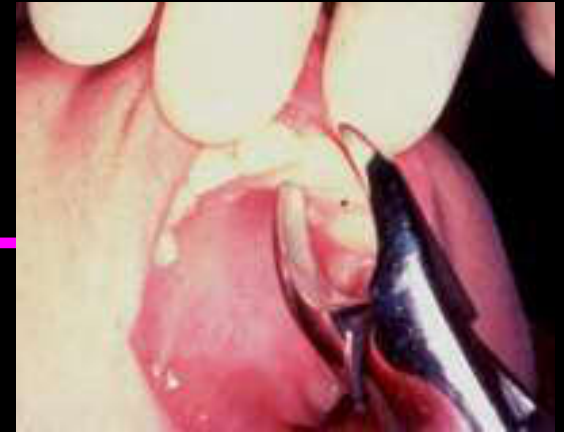

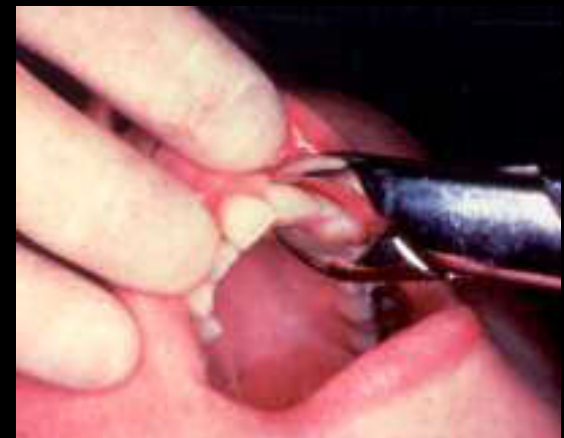

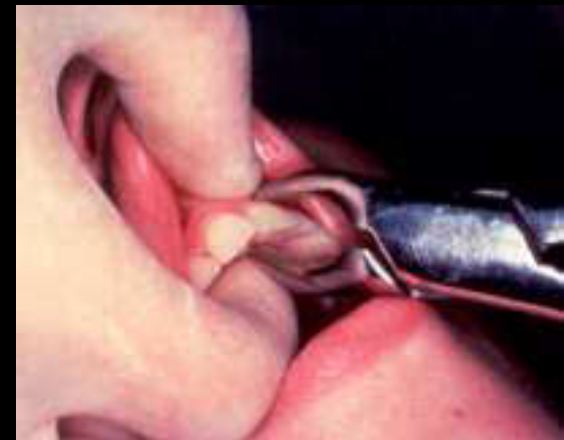

Forceps delivery of tooth



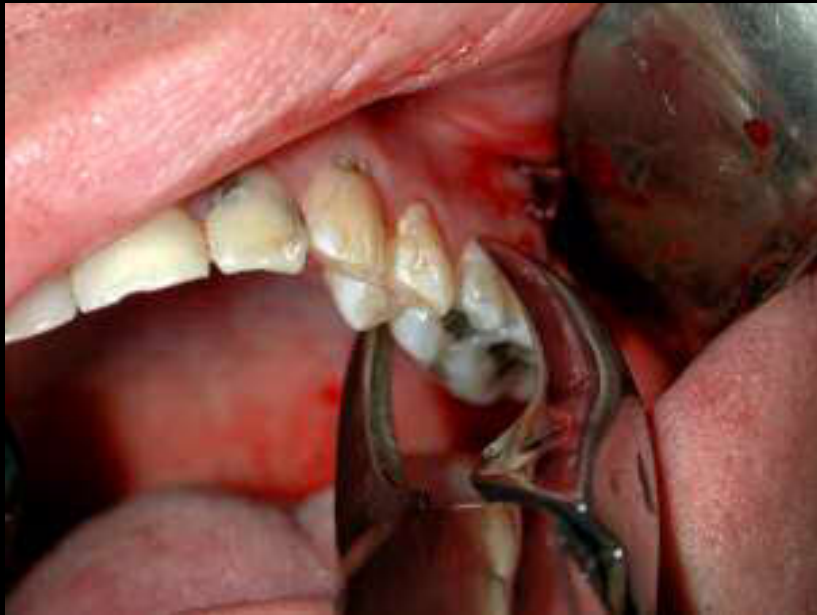

- First pressure directed towards end of root
- Maintain only enough pressure to engage tooth with beaks
- Slow & steady luxation of tooth back and forth
- Expands bone around tooth to the point that tooth can be removed from alveolus
- Technique varies based on location

Anterior tooth technique (most cases)

- Roots of teeth mostly cylindrical
- Luxate first to facial
- Then luxate to lingual
- As tooth loosens, rotate and deliver



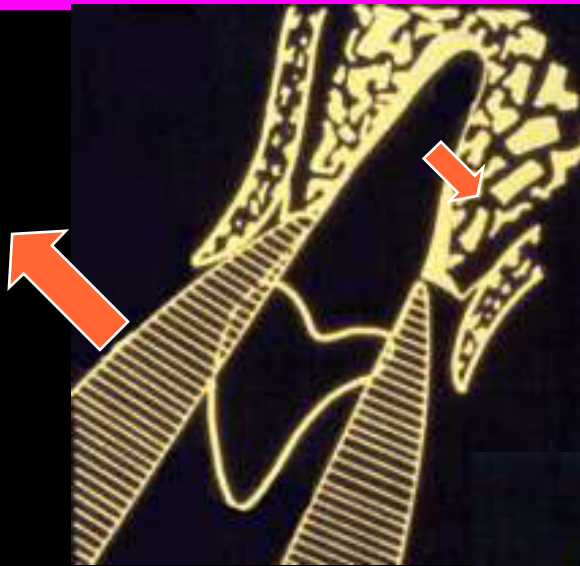

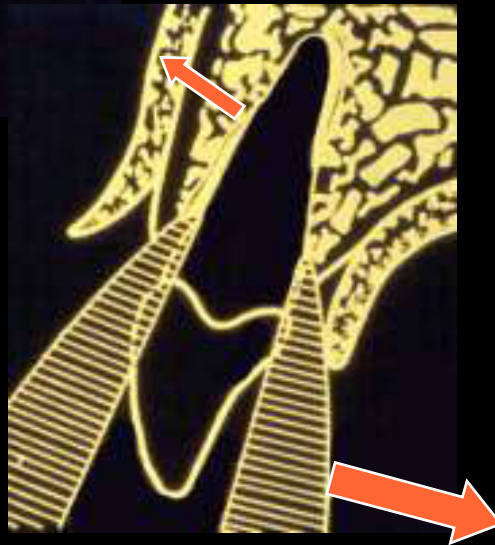

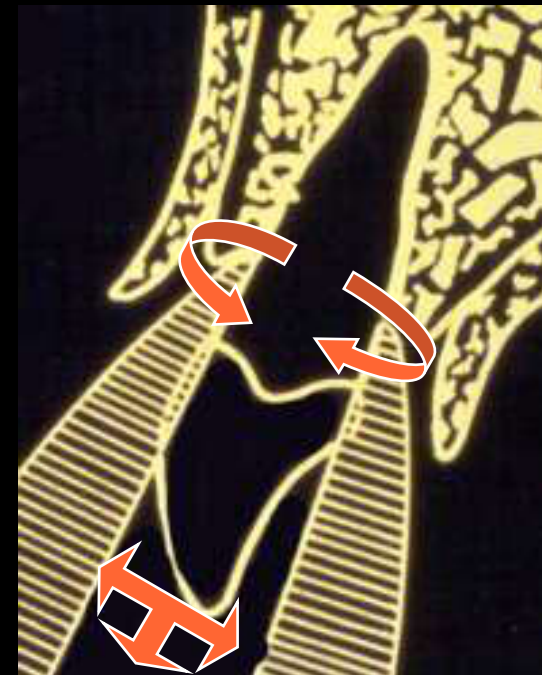

Posterior tooth technique (most cases)



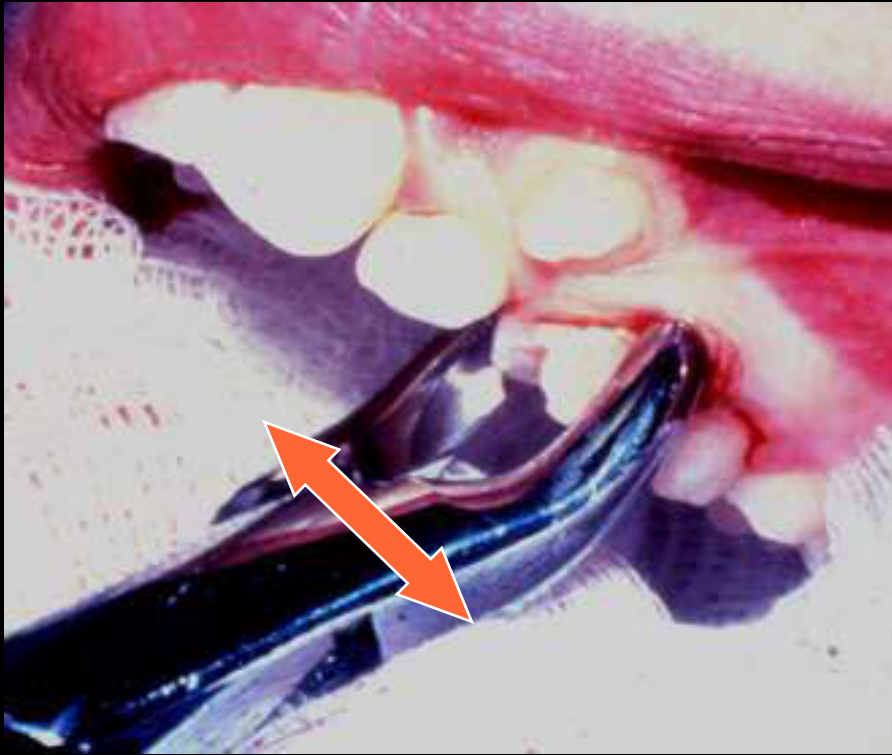

- Similar technique as anterior tooth, BUT
- Teeth usually multi-rooted, rotation not possible
- Use predominately facial/lingual rotation to slowly expand alveolar plate before attempting to deliver

After extraction

- ◆ Check for root completeness
 - If root is fractured:
can attempt remove root fragments if observed, otherwise
annotate so follow-up can be accomplished
- ◆ Irrigate socket with saline
- ◆ Evaluate need for suture
- ◆ Use finger pressure to compress expanded alveolar bone
- ◆ Place slightly moistened gauze over socket and apply pressure

Instructions to patient

- ◆ Instructions for pain meds
- ◆ Apply pressure to gauze for one hour
- ◆ No excessive spitting
- ◆ No vigorous rinsing
- ◆ No drinking through straw
- ◆ Avoid tobacco use

Post extraction complications

- ◆ Pain
- ◆ Bleeding
- ◆ Swelling
- ◆ Dry Socket

Post extraction complications

◆ Pain

- Reassurance, maintain pain meds

◆ Swelling

- Some post op swelling (edema) can be expected due to trauma of surgery
- Usually resolves 24-36 hours post op
- Swelling after 36 hours may indicate infection

Post extraction complications

◆ Bleeding

- Normal oozing 6-12 hours post op common
- Maintain pressure with good packing
- Look for “liver clot”
 - » Remove with suction and apply pressure until hemostasis obtained

Post extraction complications

◆ Dry Socket

- due to loss of clot, exposed bone in socket
- usually mand molars
- increase in acute, throbbing pain after 48 hrs (2-5 days)
- pain radiates to ipsilateral ear
- Analgesics ineffective
- fetid odor



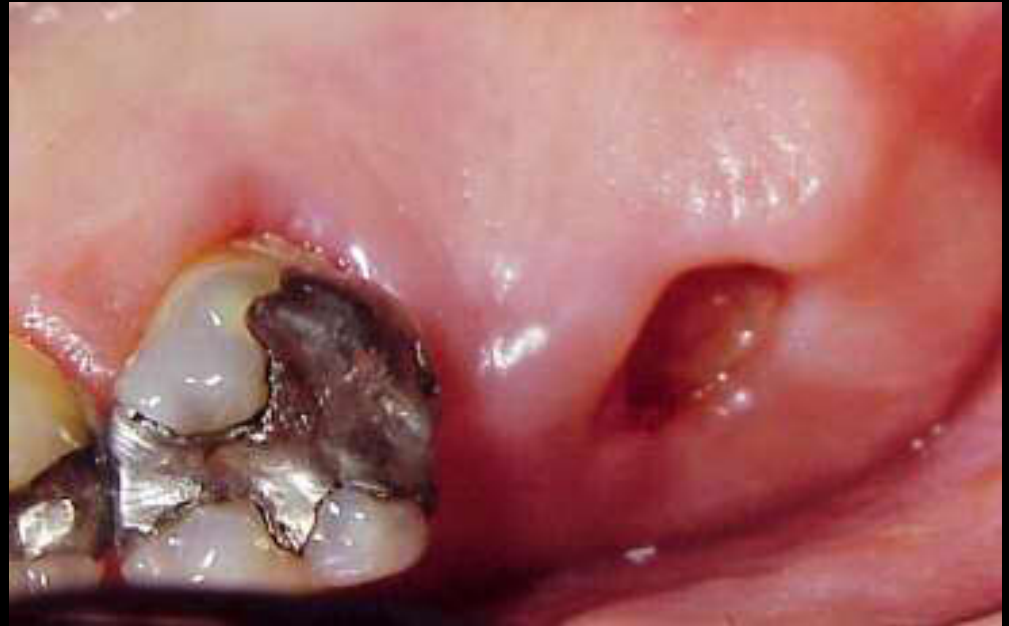

Post extraction complications

◆ Dry Socket Treatment

- Anesthesia
- Irrigation
- Pack socket with iodoform gauze + eugenol
- Pain meds
- Repeat q 24hrs until symptom-free, and then remove packing



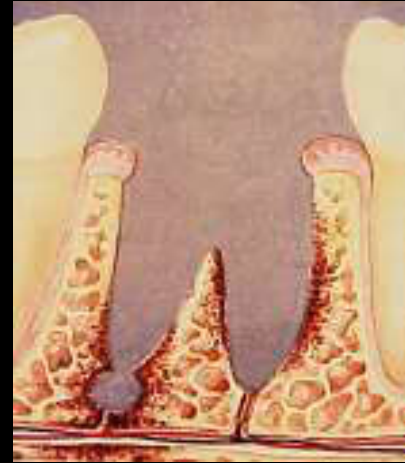

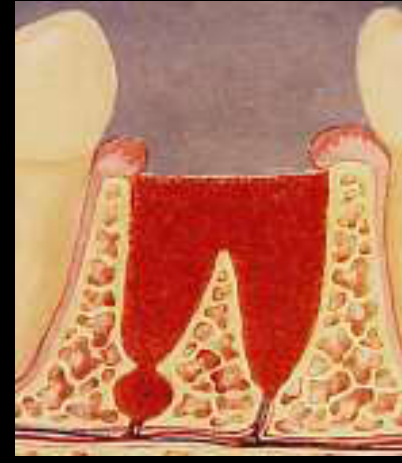

Bony Fill and Maturation



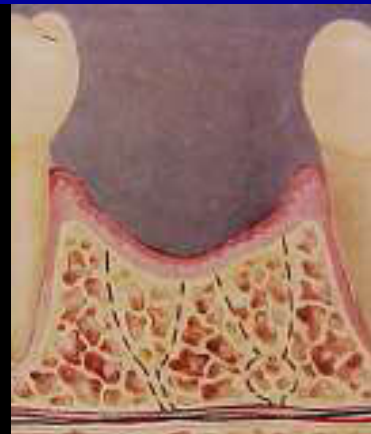

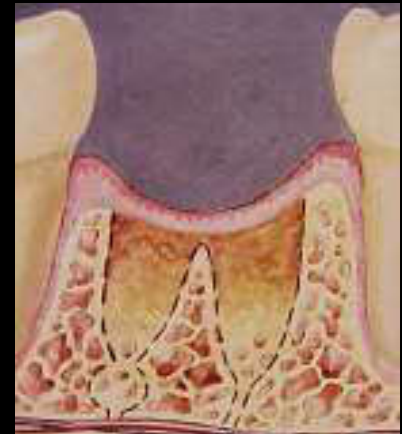

References/Additional Resources

- ◆ Andreasen JO, Andreason FM, Anderson L. *Textbook and Color Atlas of Traumatic Injuries to the Teeth*, 4th Edition. Ames: Blackwell Publishing, 2007.
- ◆ Kerns DG. Acute Periodontal Conditions. In: Rose LF. Mealey BL. eds. *Periodontics Medicine, Surgery, and Implants*, 1st ed. St. Louis: Elsevier Mosby, 2004:214-236.
- ◆ Topazian RG, Goldbert MH, Hupp JR, *Oral and Maxillofacial Infections*, 4th Edition, Philadelphia, WB Saunders: 2002.
- ◆ Fonseca RJ, Walker RV, Betts NJ, *Oral and Maxillofacial Trauma Vol 1 & 2*, 3rd Edition. Philadelphia: WB Saunders, 2005.
- ◆ Miloro M, Ghali GE, Larsen PE, Waite P, Petersons *Principles of Oral and Maxillofacial Surgery Vol 1 & 2*. Ontario: BC Decker Inc, 2004.